

IMAGES IN CARDIOLOGY

Malposition of the pacemaker lead in the left ventricle

Pacemaker mal posicionado no ventrículo esquerdo

Eva M. Benito Martín*, Jose M. Rubín López, Cecilia Corros Vicente,
Jesus M. De La Hera Galarza, Maria Martín Fernández

Servicio de Cardiología, Hospital Central de Asturias, Oviedo, Spain

Received 4 December 2012; accepted 19 January 2013

Available online 18 July 2013

A 70-year-old woman with a permanent VVI pacemaker implanted two years previously for advanced atrioventricular block came to our emergency department due to chest pain, dyspnea and palpitations for the past two

hours. An electrocardiogram performed at that time showed atrial fibrillation at 140 bpm. After electrical cardioversion, the electrocardiogram during ventricular pacing showed a right bundle branch block pattern (Figure 1). No chest

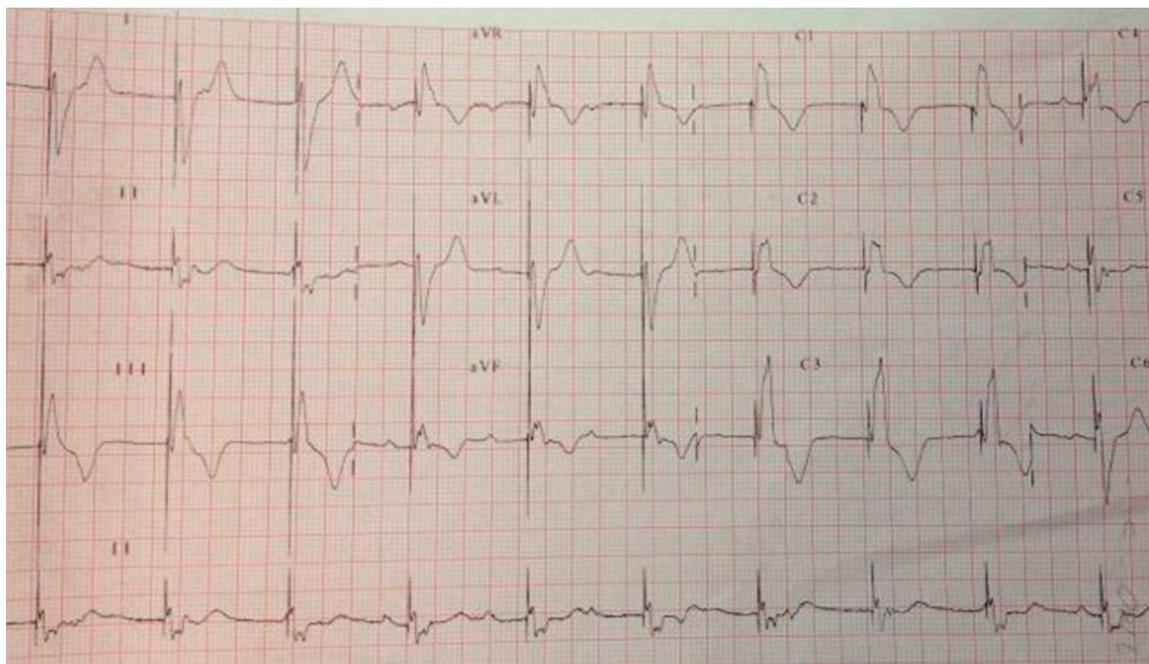

Figure 1 Electrocardiogram.

* Corresponding author.

E-mail address: evabenmar@hotmail.com (E.M. Benito Martín).

X-ray was performed at that time, but a previous one was investigated (Figure 2). A transthoracic echocardiogram (Figure 3) suggested malposition of the pacemaker lead in the left ventricle with right atrial and ventricular dilatation, so a three-dimensional transesophageal echocardiogram (Figure 4) was obtained that showed the pacemaker lead passing through a 2-cm interatrial communication and the mitral valve, and finally into the left ventricle.

Pacemaker lead malposition in the left ventricle is an uncommon complication but probably underdiagnosed due to its asymptomatic character in most cases.

This complication should be considered when right bundle branch block is seen on a pacing electrocardiogram and the pacemaker lead has a posterior position on the lateral chest X-ray. A definitive diagnosis is obtained by echocardiography.

In asymptomatic patients, long-term anticoagulation therapy is preferred but in this case, with a symptomatic interatrial communication, we decided on surgical retraction of the lead and permanent closure of the septal defect.



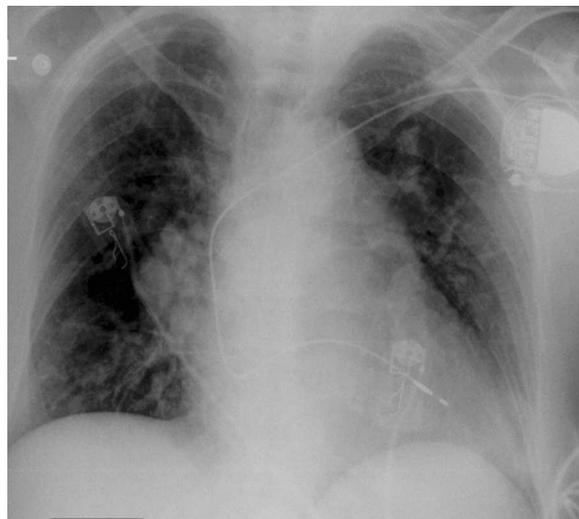

Figure 2 Chest X-ray.

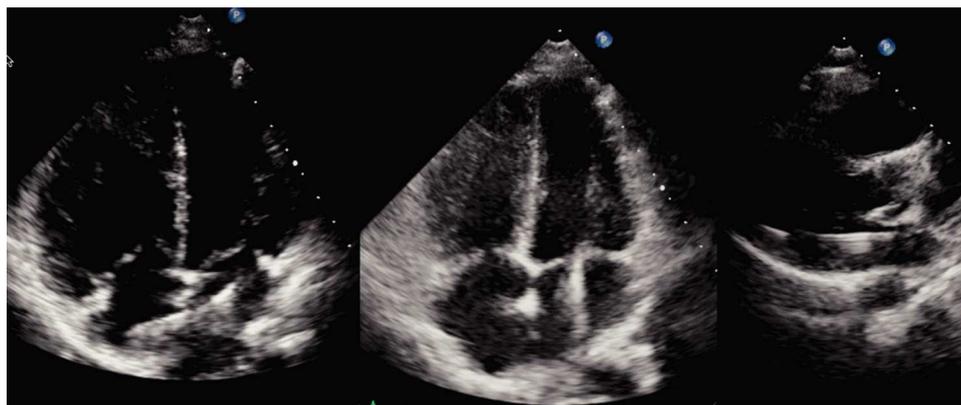

Figure 3 Transthoracic echocardiogram.

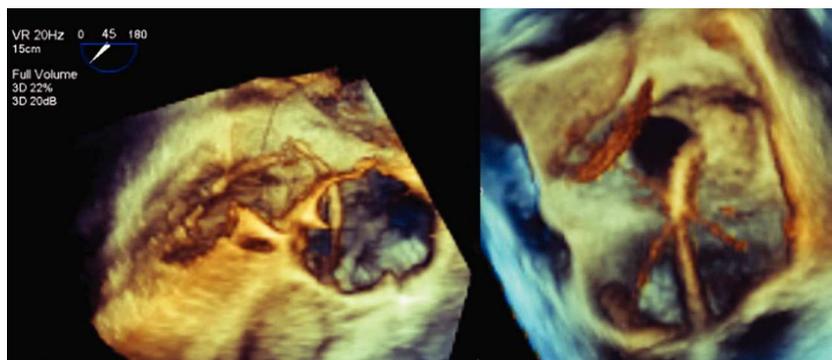

Figure 4 Three-dimensional transthoracic echocardiogram.

Ethical disclosures

Protection of human and animal subjects. The authors declare that no experiments were performed on humans or animals for this study.

Confidentiality of data. The authors declare that no patient data appear in this article.

Right to privacy and informed consent. The authors declare that no patient data appear in this article.

Conflicts of interest

The authors have no conflicts of interest to declare.