





### IMAGE IN CARDIOLOGY

# Intracavitary mass in echocardiography: A rare manifestation of serous ovarian carcinoma



## Massa intracavitária na ecocardiografia: uma manifestação rara de carcinoma seroso de ovário

Arnold Mendez-Toro<sup>a</sup>, Andres Felipe Linares-Vaca<sup>b,\*</sup>

<sup>a</sup> Department of Cardiology, Universidad Nacional de Colombia, Hospital Universitario Nacional de Colombia, Colombia <sup>b</sup> Department of Internal Medicine, Universidad Nacional de Colombia, Hospital Universitario Nacional de Colombia, Colombia

Received 4 September 2020; accepted 28 September 2020

Inferior vena cava (IVC) syndrome is a condition due to thrombus, extension of a tumor, extrinsic compression or intrinsic caval disease. Tumor invasion of the IVC includes renal carcinoma, adrenal carcinoma, pheochromocytoma and retroperitoneal metastatic disease from ovarian, cervical or prostate carcinoma. Computed tomography, magnetic resonance and cardiac ultrasound are often necessary to make a diagnosis.

A 45-year-old female with no past medical history presented to the hospital with six months of dry cough, associated with diffuse abdominal pain and lower extremity edema. On physical examination, grade two lower extremity edema and ascites were found. The results of the laboratory tests demonstrated elevated Ca-125. Abdominal tomography was performed showing left complex adnexal mass and lobulated hepatic mass with compression and displacement of inferior vena cava and right atrial extension (Figure 1A and 1B). Transthoracic echocardiography documented echodense mass of 32 mm $\times$ 31 mm, area 9.8 cm<sup>2</sup>, suggestive of intracavitary right atrial thrombus (Figure 2A, 2B and 2C, Video 1A-1C in supplemental material), left ventricular ejection fraction and diastolic function were normal and the valves had no pathologic changes. Cardiac magnetic resonance was not performed. Additionally, Holter electrocardiogram recorded atrial tachycardia. Anticoagulation was initiated. Left oophorectomy was performed based on results of diagnosis of serous ovarian carcinoma. Liver, neck and bone metastatic disease was observed. Chemotherapy with carboplatin and paclitaxel was started. Currently, patient is receiving the second cycle of chemotherapy,

\* Corresponding author.

E-mail address: aflinaresv@unal.edu.co (A.F. Linares-Vaca).

<sup>2174-2049/© 2021</sup> Sociedade Portuguesa de Cardiologia. Published by Elsevier España, S.L.U. This is an open access article under the CC BY-NC-ND license (http://creativecommons.org/licenses/by-nc-nd/4.0/).

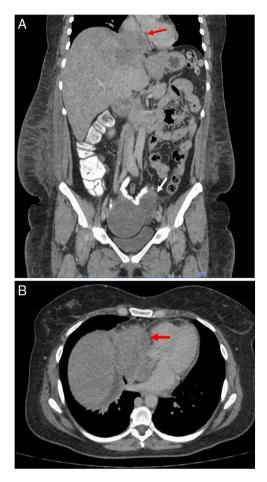

**Figure 1** A: Coronal thoracic computed tomography showing left complex adnexal mass (white arrow) and lobulated hepatic mass with compression and displacement of inferior vena cava and right atrial extension (red arrow). B: Axial thoracic computed tomography showing mass with right atrial extension (red arrow).

symptoms have been relieved without cardiovascular events. Control images will be performed after chemotherapy has been completed to assess therapy response.

Treatment of inferior vena cava syndrome has not been clearly described, but presumably it involves treating the underlying cause. Anticoagulation with dalteparin continues. This case is important because imaging and clinical symptoms can lead to detection of malignancy.

#### Funding

No funding was used in support of this manuscript.

#### Authors' contributions

All authors contributed significantly to the manuscript. All authors provided critique and feedback on the manuscript.

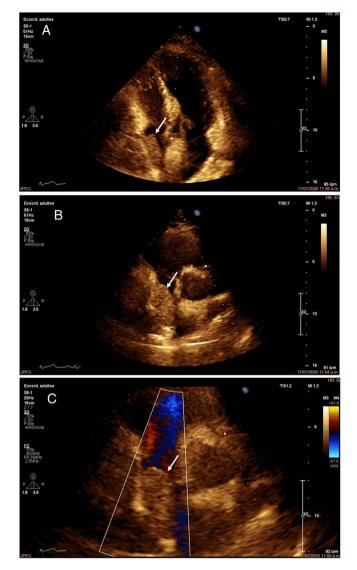

**Figure 2** A: Transthoracic echocardiography showing echodense mass of  $32 \text{ mm} \times 31 \text{ mm}$ , area  $9.8 \text{ cm}^2$  within right atrium suggestive of mass or intracavitary thrombus (white arrow). C: Transthoracic echocardiography showing mass within right atrium (white arrow). B: Transthoracic echocardiography showing restriction to color flow Doppler (white arrow).

All authors read and approved the final version of the manuscript.

#### **Conflicts of interest**

The authors have no conflicts of interest to declare.

#### Appendix A. Supplementary material

Supplementary material associated with this article can be found in the online version at doi:10.1016/j.repc.2020.09.013.