

## Revista Portuguesa de **Cardiologia**Portuguese Journal of **Cardiology**



www.revportcardiol.org

IMAGE IN CARDIOLOGY

## Embolization of a left atrial appendage closure device



## Embolização de dispositivo de encerramento do apêndice auricular esquerdo

Alzira Nunes<sup>a,\*</sup>, Diana Pissarra<sup>b</sup>, Marta Tavares Silva<sup>a,c</sup>, Pedro Bernardo Almeida<sup>a</sup>, João Carlos Silva<sup>a</sup>, Maria Júlia Maciel<sup>a,c</sup>

Received 20 November 2019; accepted 4 December 2019 Available online 20 January 2021

A 68-year old hypertensive man with diabetes and a history of persistent atrial fibrillation and an ischemic cerebral event, was referred for percutaneous left atrial appendage (LAA) closure. He was at high thromboembolic risk based on a CHA2DS2-VASc score of five and oral anticoagulants were contraindicated due to a firearm-related brain injury. A preprocedure transesophageal echocardiogram (TOE) showed a LAA compatible with percutaneous closure (Figure 1A). It was performed under general anesthesia and with TOE guidance. After transseptal puncture, a windsock-shaped LAA with a landing zone of 31 mm was observed on fluoroscopy (Figure 1B). Based on TOE and fluoroscopy measurements, a

34-mm Amplatzer Amulet device was chosen and deployed in the LAA with a residual leak of 3 mm. Once in place, device stability was confirmed: tire shape of the lobe, concavity of the disk and good separation of the lobe from the disk (Figure 2-A); device lobe was aligned with appendage neck and more than two thirds of the device lobe was located distal to the circumflex artery (Figure 2B and C). The next day, he was asymptomatic and hemodynamically stable, however, a routine chest X-ray (Figure 3A) and transthoracic echocardiogram (Figure 3B and C) showed embolization of the LAA device into the left ventricular outflow tract, without impairment of mitral valve function. Because of the risk

E-mail address: zira.nunes.2@gmail.com (A. Nunes).

a Serviço de Cardiologia, Centro Hospitalar Universitário de São João, E.P.E., Porto, Portugal

<sup>&</sup>lt;sup>b</sup> Serviço de Cirurgia Cardiotorácica, Centro Hospitalar Universitário de São João, E.P.E., Porto, Portugal

<sup>&</sup>lt;sup>c</sup> Faculdade de Medicina da Universidade do Porto, Porto, Portugal

<sup>\*</sup> Corresponding author.

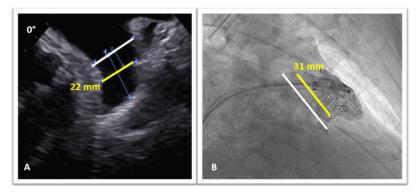

**Figure 1** Transesophageal echocardiogram (A) and fluoroscopy (B) images showing the diameter of the left atrial appendage at the landing zone (yellow lines) 10 mm inside the left atrial appendage orifice (gray lines).

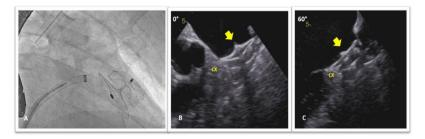

**Figure 2** Fluoroscopy (A) and transesophageal echocardiogram (B and C) images showing correct Amplatzer Amulet device implantation in the left atrial appendage (arrows). CX indicates circumflex artery.

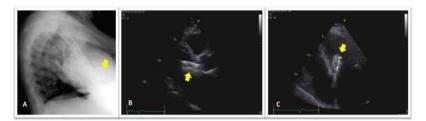

**Figure 3** Lateral chest X-ray view (A) and two-dimensional transthoracic echocardiogram parasternal long-axis (B) and apical four-chamber (C) views revealing embolized device in the left ventricle outflow tract (arrows).

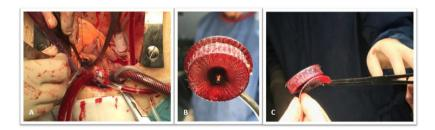

**Figure 4** Intraoperative image (A) shows the embolized left atrial appendage closure device being removed from the left ventricular outflow tract just below the aortic valve plane. Extraoperative images (B and C) showing the removed device.

of damage to the aortic and mitral valves by the device unfolded anchoring barbs, urgent surgical device removal (Figure 4) and appendage amputation was the first line strategy and the procedure was uneventful.

## Conflicts of interest

The authors have no conflicts of interest to declare.