

# Revista Portuguesa de **Cardiologia**Portuguese Journal of **Cardiology**

www.revportcardiol.org



IULUUI

### IMAGE IN CARDIOLOGY

## Mid-aortic syndrome in a patient with neurofibromatosis type 1



Síndrome da aorta média em paciente com neurofibromatose tipo 1

Sara P. Magalhães a,\*, Nuno Morenob, Nuno Alvesa, Fernanda Reisa

Received 16 January 2016; accepted 26 July 2016 Available online 30 January 2017

Mid-aortic syndrome is an uncommon condition characterized by constriction of the distal thoracic and/or abdominal aorta and its branches.

A 43-year-old male patient with a history of neurofibromatosis type 1 (NF-1) was referred to our hospital for resistant arterial hypertension. At physical examination he presented asymmetric elevated blood pressure in the extremities, higher in the upper limbs. An echocardiogram was performed and showed moderate left ventricular hypertrophy, without signs of coarctation of the aorta. As a part of workup for hypertension, computed tomography (CT) was performed, which showed an abnormal aorta with severe narrowing and a saccular aneurysm at the level of the renal arteries (Figures 1 and 2). There was extensive collateral blood flow through hypertrophic lumbar, epigastric and mesenteric arteries and the left renal artery showed subtotal stenosis at its origin, causing atrophy of the left kidney (Figure 3). Additional angiographic study enabled a final diagnosis. There were also subcutaneous and retroperitoneal neurofibromas.

Mid-aortic syndrome usually presents with arterial hypertension and is commonly diagnosed in children or young adults. It can be associated with Williams syndrome,

**Figure 1** Sagittal plane reformation showing severe narrowing of the aorta (arrow) and a saccular aneurysm (star) at the level of the renal arteries. Metal artifacts caused by spinal surgical procedure (S) can also be seen.

E-mail address: sarapintomagalhaes@sapo.pt (S. P. Magalhães).

<sup>&</sup>lt;sup>a</sup> Servico de Radiologia do Centro Hospitalar do Porto, Porto, Portugal

<sup>&</sup>lt;sup>b</sup> Serviço de Cardiologia do Centro Hospitalar Tâmega e Sousa, Penafiel, Portugal

 $<sup>^{\</sup>ast}$  Corresponding author.

148 S. P. Magalhães et al.

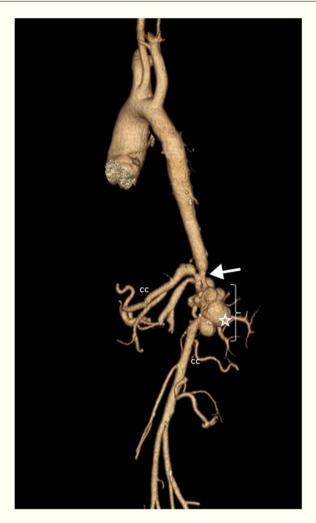

**Figure 2** Three-dimensional angiographic sequences demonstrating collateral circulation with engorged vessels (CC), a saccular aneurysm (star) and aortic stenosis (arrow).

Takayasu arteritis, NF-1, Alagille syndrome and Moyamoya disease. Surgery is the primary treatment when it is associated with renovascular hypertension and visceral artery stenosis. Endovascular therapy can be performed in patients with discrete aortic stenosis; however, due to inherent arterial wall anomalies, vascular complications increase

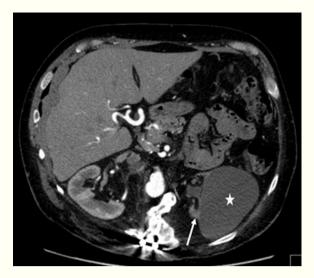

**Figure 3** Axial computed tomography scan showing atrophy of the left kidney caused by subtotal renal artery stenosis (arrow) and a left simple renal cyst (star).

after percutaneous procedures, thus making them poor options. Our patient refused surgical procedures and has been treated with medical therapy. Prognosis is generally good, but the syndrome may have high morbidity and mortality if left untreated.

#### **Ethical disclosures**

**Protection of human and animal subjects.** The authors declare that no experiments were performed on humans or animals for this study.

**Confidentiality of data.** The authors declare that no patient data appear in this article.

**Right to privacy and informed consent.** The authors declare that no patient data appear in this article.

### Conflicts of interest

The authors have no conflicts of interest to declare.