

# Revista Portuguesa de **Cardiologia**Portuguese Journal of **Cardiology**



www.revportcardiol.org

IMAGE IN CARDIOLOGY

## Inferior wall acute myocardial infarction or something else?



Enfarte agudo do miocárdio da parede inferior ou algo mais?

Leandro Rassi\*, Rita Rodrigues, Catarina Sá, Tatiana Duarte, Ricardo Santos, Rui Caria

São Bernardo Hospital, Department of Cardiology, Setúbal, Portugal

Received 21 July 2015; accepted 21 November 2015 Available online 24 February 2016

The authors present the case of an 83-year-old male with a history of hypertension, appendectomy and cervical spine surgery who presented at the emergency department with epigastric pain and dyspnea at rest for six hours. The physical examination was compatible with refractory acute pulmonary edema requiring endotracheal intubation and ventilation. The electrocardiogram showed sinus rhythm with ST-segment elevation in the inferior leads. The emergent coronary angiography revealed three-vessel disease with distal occlusion of the right coronary artery (Figure 1, Videos 1 and 2). Primary angioplasty was performed successfully (Figure 2, Video 3). During the procedure a contrast retention image was observed apparently synchronous with the cardiac/respiratory cycle (Figure 3, Video 4). The first possibility that came to mind was an aortic dissection. which was excluded by an anteroposterior projection, which showed that the image was in the midline (Figure 4, Videos 5 and 6). A chest computed tomography scan was then requested to rule out the presence of a fistula (esophageal or bronchial), which revealed that the image corresponded to retention of contrast in the medullary canal from myelography performed in the 1980s (Figure 5A and B).

Myelography is still used in the study of patients with suspected atrophic or degenerative changes in the spinal cord. Current soluble contrast agents have less acute and

**Figure 1** Distal occlusion of the right coronary artery (arrow).

chronic neurotoxicity than previously used agents and do not need to be removed. In the case presented it was not possible to obtain information as to why the contrast agent was not removed after the procedure.

E-mail address: leandrorassi6@gmail.com (L. Rassi).

<sup>\*</sup> Corresponding author.

192 L. Rassi et al.

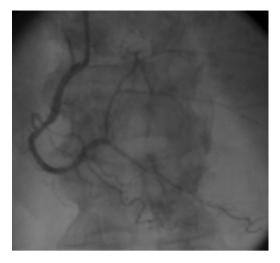

**Figure 2** Successful primary angioplasty of the right coronary artery.

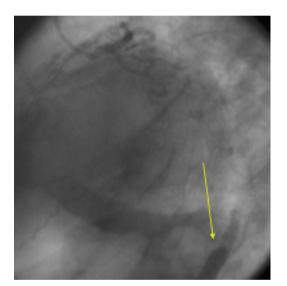

**Figure 3** Contrast retention image on coronary angiography (arrow).

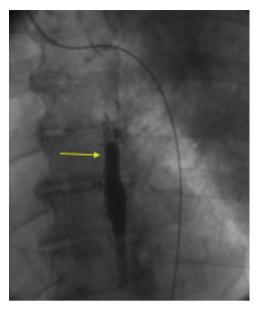

**Figure 4** Coronary angiography, anteroposterior projection, showing the contrast retention image in the midline (arrow).

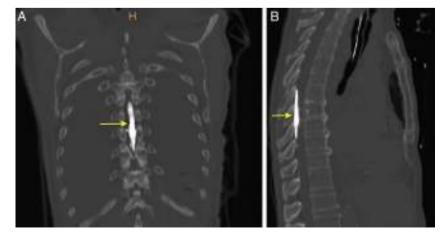

Figure 5 Chest computed tomography scan showing contrast retention in the medullary canal (arrows).

#### **Ethical disclosures**

**Protection of human and animal subjects.** The authors declare that no experiments were performed on humans or animals for this study.

**Confidentiality of data.** The authors declare that no patient data appear in this article.

**Right to privacy and informed consent.** The authors declare that no patient data appear in this article.

#### Conflicts of interest

The authors have no conflicts of interest to declare.

### Appendix A. Supplementary material

Supplementary material associated with this article can be found in the online version at doi:10.1016/j.repc.2015.11.007.