

Revista Portuguesa de **Cardiologia**Portuguese Journal of **Cardiology**



www.revportcardiol.org

CASE REPORT

Multiple left ventricular aneurysms in a young female



Abhishek P. Raval*, Anand Shukla, Rajiv Garg, Yashpal Rana, Komal Shah

U.N. Mehta Institute of Cardiology and Research Centre (UNMICRC), Ahmedabad, India

Received 18 November 2014; accepted 2 September 2015 Available online 3 February 2016

KEYWORDS

Chest radiograph; Coronary angiogram; Cardiac catheterization; Ventriculogram; Cardiac magnetic resonance imaging; Aneurysm Abstract Multiple left ventricular aneurysms (LVAs) are rare, especially in a young female. A 29-year-old woman presented vague symptoms. Multiple LVAs were revealed and confirmed on different imaging modalities, including chest radiography, echocardiography, contrast ventriculography and cardiac magnetic resonance imaging. Detailed work-up for probable etiologies including ischemic, infectious, inflammatory and autoimmune causes was negative. In the absence of angina, decompensated congestive heart failure, arrhythmias and embolism, the patient was managed conservatively, with excellent mid-term outcome.

© 2016 Sociedade Portuguesa de Cardiologia. Published by Elsevier España, S.L.U. All rights reserved.

PALAVRAS-CHAVE

Radiografia de tórax; Angiografia coronária; Cateterismo cardíaco; Ecografia ventricular; Ressonância magnética cardíaca; Aneurisma

Múltiplos aneurismas do ventrículo esquerdo numa jovem

Resumo Múltiplos aneurismas no ventrículo esquerdo (MAVE) são uma situação rara em especial numa jovem que apresentou queixas vagas. Vários MAVE foram revelados e confirmados em diferentes modalidades de imagem. A doente submeteu-se a radiografia de tórax, ecocardiografia, ecografia de contraste e ressonância magnética cardíaca. A investigação minuciosa de etiologias isquémica, infecciosa, inflamatória e autoimune foi negativa. Dada a ausência de angina, insuficiência cardíaca congestiva, arritmias e embolia, a doente foi tratada de forma conservadora apresentando um excelente prognóstico a médio prazo.

© 2016 Sociedade Portuguesa de Cardiologia. Publicado por Elsevier España, S.L.U. Todos os direitos reservados.

E-mail address: docabs4u@gmail.com (A.P. Raval).

^{*} Corresponding author.

113.e2 A.P. Raval et al.

Introduction

Left ventricular aneurysm (LVA) is usually defined as a segment of the ventricular wall that exhibits paradoxical systolic expansion; the term is generally reserved for a discrete, dyskinetic area of the left ventricular (LV) wall with a broad neck. ^{1,2} It most frequently develops after myocardial infarction (MI). ³ However, other causes may be infectious, inflammatory, metabolic or autoimmune in nature. Multiple idiopathic LVAs are distinctly unusual and rarely reported. The clinical spectrum ranges from asymptomatic to congestive heart failure (CHF) to life-threatening ventricular arrhythmias and cardiac arrest. ^{3,4} Herein, we report the case of a young female with multiple large LVAs, managed conservatively in the absence of overt CHF, arrhythmias and embolism, with excellent outcome.

Case report

A 29-year-old woman presented with easy fatigability and chest discomfort for several months. These symptoms were insidious in onset and progressed little. There was no history of palpitations, syncope or dyspnea. She was hemodynamically stable with diffuse apex beat shifted downward and outward. The chest radiograph showed calcified LV apical and basal aneurysms. The electrocardiogram showed no pathological Q waves and normal precordial R-wave progression (Figure 1). Two-dimensional transthoracic echocardiography (iE33 xMATRIX, Philips Healthcare, Andover, MA, USA) showed moderate LV dysfunction; multiple LVAs (large apical aneurysm, moderate sized submitral aneurysm, and basal anterior aneurysm); normal contractility of the rest of the LV wall; and normal valves, other chambers and great vessels (Figure 2). The echocardiogram showed continuity of the myocardium of the aneurysms with the rest of the myocardium. Color flow Doppler showed flow in and out of the aneurysms.

The coronary angiogram (Philips Medical Systems, Nederland B.V.) showed normal epicardial coronaries. Catheterization showed LV pressure of 114/3 mmHg. Systemic and pulmonary arterial, right atrial and ventricular pressures were also normal. The left ventriculogram showed a large LV apical aneurysm with a heavily calcified thrombosed distal part, a large aneurysm of the basal anterior wall with a smooth and calcified distal part, and a moderate sized submitral aneurysm. All the aneurysms had large necks, poor contractility and paradoxical systolic filling. Contrast clearance was slightly delayed by a beat (Figure 3).

To further evaluate LV function and anatomy and the shape of the aneurysms and to differentiate between true and pseudoaneurysms, magnetic resonance imaging (MRI) (Achieva 1.5 T system, Philips Healthcare, Andover, USA) was performed. Using a dedicated cardiac coil, images were acquired with electrocardiographic gating and balanced turbo field echo/fast field echo in short-axis, vertical long-axis, 4-chamber and transverse planes, followed by perfusion studies and delayed contrast-enhanced imaging. These showed LV ejection fraction of 39.5% and stroke volume of 55.4 ml. Images were analyzed for the location of aneurysms, maximal internal width of the orifice, and maximal parallel internal diameter. The largest outpouching on the anterolateral wall of the LV showed thinning of the overlying myocardium (thickness 3.5 mm). The neck and maximum diameter were both 24 mm and the ratio of maximal internal width of the orifice and maximal parallel internal diameter was 1.0. There was no delayed pericardial enhancement. All these findings suggested that this was a true aneurysm. Other aneurysms on the anterior wall and submitral area were smaller and had similar characteristics (Figure 4). MRI ruled out inflammatory and infiltrative disorders.

The patient denied a history of rheumatic or systemic diseases, toxin exposure or chest trauma. There was no involvement of skin, mucosa or other organ systems. Family history was insignificant for CHF, cardiomyopathy,

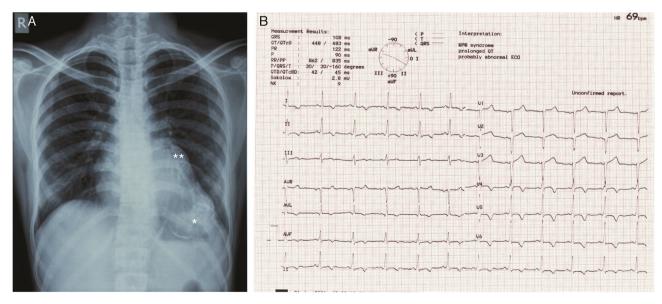

Figure 1 (A) Chest radiograph in posteroanterior view showing large calcified left ventricular apical aneurysm (*) and basal aneurysm (**); (B) electrocardiogram showing no pathological Q waves and normal progression of precordial R wave.

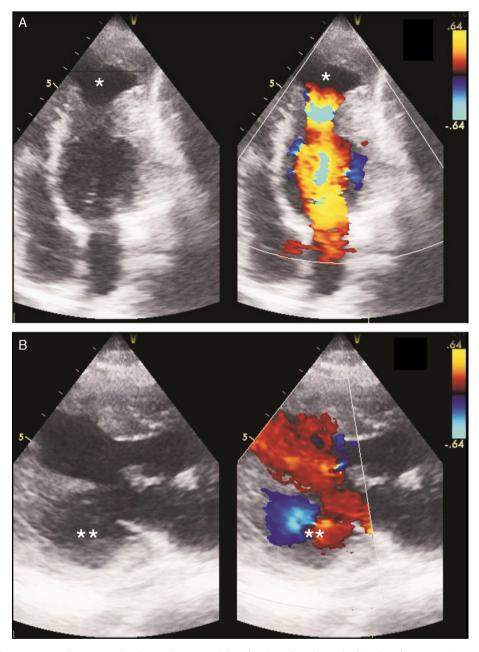

Figure 2 Transthoracic two-dimensional echocardiogram with color Doppler. (A) Apical 4-chamber view in systole showing apical aneurysm (*); (B) parasternal long-axis view in diastole showing submitral aneurysm (**).

arrhythmias or sudden cardiac death. Serum levels of inflammatory markers (erythrocyte sedimentation rate and C-reactive protein), cardiac biomarkers and serum protein electrophoresis were normal. Investigations for Chagas disease, syphilis, sarcoidosis, tuberculosis, connective tissue diseases, and human immunodeficiency virus (HIV) were negative. Holter monitoring performed to screen for ventricular extrasystoles and tachyarrhythmias was normal. Abdominal ultrasound showed normal liver and kidneys.

Considering the idiopathic nature of the aneurysms and the absence of overt decompensated CHF, angina, arrhythmias and embolism, the patient was considered for medical management in the form of beta-blockers to prevent arrhythmias and warfarin to prevent systemic embolism.

At 18 months of follow-up she was free of CHF, arrhythmias and embolism.

Discussion

LVAs are usually classified as congenital or acquired, i.e. arising from a cardiac or non-cardiac disorder.³ Acquired LVAs most frequently result from MI^{3,5} or coronary artery malformations such as fistulas.⁶ They may also be present in arrhythmogenic right ventricular cardiomyopathy,⁷ hypertrophic cardiomyopathy,⁸ and myocarditis.⁹ Underlying non-cardiac systemic diseases include sarcoidosis,¹⁰ Chagas disease,¹¹ lupus erythematosus,¹² Behcet's disease,¹³

113.e4 A.P. Raval et al.

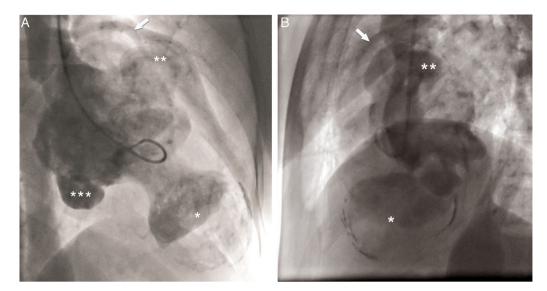

Figure 3 Left ventriculogram. (A) Right anterior oblique view in diastole showing apical aneurysm (*), basal anterior aneurysm (**), submitral aneurysm (***) and normal left coronary artery branches (arrow); (B) lateral view in diastole showing LV apical aneurysm (*), basal anterior aneurysm (**) and normal left coronary artery branches (arrow).

tuberculosis,4 syphilis14 or HIV.15 As a rare complication, LVAs have also been observed in glycogen storage diseases, 16 hyperimmunoglobulin-E syndrome 17 and blunt chest trauma. 18 Congenital LVAs (occurring in the perinatal period) have been detected as early as the second trimester of gestation¹⁹ and have been associated with severe comorbidities and intrauterine death. Idiopathic LVAs (without an identifiable underlying cause) are rare. 3,20 Weakness of the LV wall, with herniation of the endocardium under the influence of ventricular pressure, and resulting in the formation of a fibrous walled aneurysm with calcium and thrombus deposits in its walls, sometimes with adhesions to the adjacent pericardium, has been suggested as the underlying pathogenesis. 21 Idiopathic submitral LVA, of nonischemic origin, a rare entity, is commonly described in young black Africans and sometimes in Caucasians.²² The higher prevalence in certain ethnic groups and the absence of a clear etiology suggest a congenital etiology. ²² Idiopathic LVA appears to be caused by an abnormality in the junction between the cardiac muscle and the fibrous structure of the heart. It can vary in size from millimeters to several centimeters. ²² These are anatomically distinct from congenital diverticula, which are defined as having only a narrow communication with the ventricle. ¹⁵ Multiple idiopathic LVAs are distinctly unusual and are rarely reported.

As with aneurysms of atherosclerotic origin, these entities may be associated with a variety of symptoms, including chest discomfort, ²⁰ ventricular tachyarrhythmias leading to sudden cardiac death, ³ angina, ²³ CHF, ⁴ or recurrent thromboembolism. ²⁰ The tissue of the LVA has been described as inhomogeneous, with viable, normal myocytes, fibrotic tissue, and/or hypertrophic myocytes. ^{3,4,24} This may

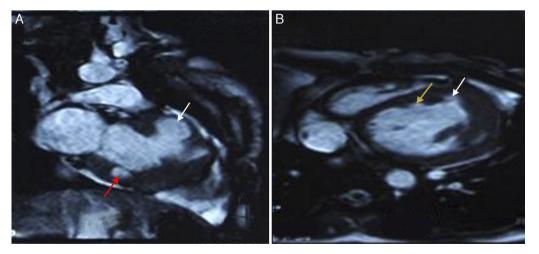

Figure 4 Cardiac magnetic resonance imaging. (A) Bright-blood image showing apical aneurysm (white arrow) and submitral aneurysm (red arrow) in vertical long-axis view; (B) bright-blood image showing apical aneurysm (white arrow) and anterior aneurysm (yellow arrow) in 4-chamber view.

well represent an arrhythmogenic substrate due to local conduction delay and dispersion of excitability and refractoriness, which may be augmented by catecholamines during exercise or mental stress. ²⁵ A study has demonstrated that inflammatory LV microaneurysms, often of viral origin, can be a cause of idiopathic ventricular tachyarrhythmias. ²⁶ In addition, large aneurysms interfere with LV performance through loss of contractile tissue due to mixture of scar tissue and viable myocardium and also by a paradoxical expansion, ¹ leading to CHF.

LVAs have been depicted and characterized by various imaging modalities.3 Radionuclide ventriculography and echocardiography can demonstrate LVAs more readily. 1 A definitive diagnosis of LVA is best made non-invasively by echocardiography, which also helps in distinguishing a true from a pseudoaneurysm based on the demonstration of a narrow neck in relation to cavity size in the latter.²⁷ The myocardium surrounding a true aneurysm is in continuity with the rest of the myocardium, as in our case, while there is no myocardium around a pseudoaneurysm, leading to a breach in the continuity of the normal myocardium.²⁸ An abrupt discontinuity of the endocardial image between the aneurysm and adjacent normal myocardium is a characteristic finding with a pseudoaneurysm. 14 True and pseudoaneurysms can both be non-contractile or dyskinetic and may contain thrombus. 28,29 Color flow Doppler is useful in establishing the diagnosis as flow in and out of the aneurysm, as well as abnormal flow within it, can be detected. Pulsed Doppler imaging can reveal a to-andfro pattern with characteristic respiratory variation in peak systolic velocity. However, echocardiography has the limitation of occasional failure to define the neck.30

Left ventriculography is another potential tool that can detect an abnormal bulge or dyskinetic wall motion in the LV contour during systole; however, it is an invasive method. True aneurysms have a wider neck, as in our case, in contrast to the narrow neck of a pseudoaneurysm. 31,32 Contrast remains within the cavity of the pseudoaneurysm for several beats after injection. 31,32 Coronary arteries can extend on the aneurysmal wall in a true aneurysm, while, in a pseudoaneurysm with disrupted myocardium, a cavity is created by blood and pericardium and the coronaries do not drape over this paraventricular chamber. 32 A true aneurysm is less likely than a pseudoaneurysm to be secondary to MI, leading to abnormal patency of at least one of the coronary arteries. Other clues include a characteristic bulge and calcified LV silhouette on the chest radiograph, which is a specific finding but not sensitive. 1 The presence of a discrete bulge anteriorly is more in favor of a true aneurysm. 30 In the case of a pseudoaneurysm, the chest X-ray may show a pericardial mass with a characteristic notch at the border of the mass. 14 In our case, by contrast, the borders were relatively smooth and a bulge was present anteriorly.

Recently, MRI has emerged as the preferred non-invasive technique for assessment of LV shape, the degree of aneurysm thinning, and resectability. 33,34 MRI can distinguish between pericardium, thrombus, and myocardium, which are not easily distinguished by contrast ventriculography, 30 and helps resolve uncertainty between a true and a pseudoaneurysm. Contrast-enhanced MRI provides additional information on myocardial tissue characteristics, perfusion, and viability. 3 In the case of a true aneurysm, the

tissue making up the wall of the aneurysm shows delayed myocardial enhancement. As the wall of a pseudoaneurysm is composed only of pericardium, it shows no delayed myocardial enhancement: however, its border does show enhancement.³⁰ Pseudoaneurvsms may show delayed pericardial enhancement.²⁹ The ratio of maximal internal width of the orifice and maximal parallel internal diameter of 1.0 and the absence of delayed pericardial enhancement confirmed the aneurysms as true ones in the case presented.²⁹ To elucidate the pathogenesis further, radionuclide imaging techniques can be used to assess myocardial viability (2-[fluorine-18]fluoro-2-deoxy-D-glucose positron emission tomography) and regional sympathetic innervation ([iodine-123]metaiodobenzylguanidine single photon emission computed tomography).3 Endomyocardial biopsy can demonstrate myocarditis, sarcoidosis, arrhythmogenic right ventricular cardiomyopathy, or storage disease.³ Programmed ventricular stimulation can help to induce clinically silent arrhythmias. As there was no history suggestive of hemodynamically significant arrhythmias, we assessed our patient with Holter monitoring only.

Treatment and prognosis of idiopathic LVAs are dependent on their size, location, and degree of valvular involvement, CHF functional class, and presence of ventricular tachvarrhythmias. Management strategies therefore range from antiarrhythmic drugs³⁵ to ablation for ventricular tachycardia, 36 implantation of a cardioverterdefibrillator,²⁴ treatment of CHF³ or (less frequently) surgical aneurysmectomy.³⁷ The latter is carried out to improve clinical manifestations, mostly CHF but sometimes also angina, embolization, and life-threatening tachyarrhythmias. However, prospective long-term followup studies comparing the different strategies are not available. 3 Our patient was successfully managed with betablockers to prevent arrhythmias and oral anticoagulants to prevent thromboembolism. Idiopathic multiple LVAs in a young female demonstrated on ventriculography were reported to be treated conservatively with medical therapy with acceptable clinical course and without adverse clinical sequelae.20

Conclusion

Multiple LVAs in a patient can be idiopathic in nature and have varied presentations. They can be managed conservatively in the absence of angina, decompensated CHF and tachyarrhythmias.

Ethical disclosures

Protection of human and animal subjects. The authors declare that no experiments were performed on humans or animals for this study.

Confidentiality of data. The authors declare that no patient data appear in this article.

Right to privacy and informed consent. The authors have obtained the written informed consent of the patients or subjects mentioned in the article. The corresponding author is in possession of this document.

113.e6 A.P. Raval et al.

Conflicts of interest

The authors have no conflicts of interest to declare.

References

- Morrow DA, Boden WE. Stable ischemic heart disease. In: Mann DL, Zipes DP, Libby P, Bonow RO, Braunwald E, editors. Braunwald's heart disease: a textbook of cardiovascular medicine. 10th ed. Philadelphia: Elsevier Saunders; 2014. p. 1182–244.
- Mega JL, Morrow DA. ST-elevation myocardial infarction: management. In: Mann DL, Zipes DP, Libby P, Bonow RO, Braunwald E, editors. Braunwald's heart disease: a textbook of cardiovascular medicine. 10th ed. Philadelphia: Elsevier Saunders; 2014. p. 1095–154.
- Paul M, Schäfers M, Grude M, et al. Idiopathic left ventricular aneurysm and sudden cardiac death in young adults. Europace. 2006;8:607–12.
- Papagiannis J, Van Praagh R, Schwint O, et al. Congenital left ventricular aneurysm: clinical, imaging, pathologic, and surgical findings in seven new cases. Am Heart J. 2001;141: 491–9.
- Tikiz H, Atak R, Balbay Y, et al. Left ventricular aneurysm formation after anterior myocardial infarction: clinical and angiographic determinants in 809 patients. Int J Cardiol. 2002;82:7–14.
- **6.** Atsumi N, Horigome H, Mihara W, et al. Right coronary artery to left ventricular fistula associated with left ventricular aneurysm. Pediatr Cardiol. 2000;21:172–4.
- Horimoto M, Akino M, Takenaka T, et al. Evolution of left ventricular involvement in arrhythmogenic right ventricular cardiomyopathy. Cardiology. 2000;93:197–200.
- Akutsu Y, Shinozuka A, Huang TY, et al. Hypertrophic cardiomyopathy with apical left ventricular aneurysm. Jpn Circ J. 1998;62:127–31.
- 9. Frustaci A, Chimenti C, Pieroni M. Prognostic significance of left ventricular aneurysm with normal global function caused by myocarditis. Chest. 2000;118:1696–702.
- Kosuge H, Noda M, Kakuta T, et al. Left ventricular apical aneurysm in cardiac sarcoidosis. Jpn Heart J. 2001;42:265-9.
- Takeno M, Seto S, Kawahara F, et al. Chronic Chagas' heart disease in a Japanese-Brazilian traveller. A case report. Jpn Heart J. 1999;40:375–82.
- 12. Frustaci A, Gentiloni N, Caldarulo M. Acute myocarditis and left ventricular aneurysm as presentations of systemic lupus erythematosus. Chest. 1996;109:282–4.
- **13.** Han K, Siegel R, Pantuck AJ, et al. Behcet's syndrome with left ventricular aneurysm and ruptured renal artery pseudo-aneurysm. Urology. 1999;54:162.
- **14.** Ba'albaki HA, Clements SD Jr. Left ventricular aneurysm: a review. Clin Cardiol. 1989;12:5–13.
- Kane A, Hane L, Dangou JM, et al. Left ventricular aneurysm in human immunodeficiency virus infection: a case report. Arch Mal Coeur Vaiss. 1998;91:419–23.
- **16.** Toda G, Yoshimuta T, Kawano H, et al. Glycogen storage disease associated with left ventricular aneurysm in an elderly patient. Jpn Circ J. 2001;65:462–4.
- El Noor IB, Venugopalan P, Johnston WJ, et al. Ventricular aneurysm and myocarditis in a child with hyperimmunoglobulin E syndrome. Eur Heart J. 1995;16:714–5.
- Marti V, Garcia J, MaAuge J. Coronary milking-like effect caused by systolic expansion of a traumatic focal left ventricular aneurysm. Heart. 2001;85:622.

19. Sherman SJ, Leenhouts KH, Utter GO, et al. Prenatal diagnosis of left ventricular aneurysm in the late second trimester: a case report. Ultrasound Obstet Gynecol. 1996;7:456–7.

- Harris GA Jr, Wong AK, Lantz DA. Multiple idiopathic left ventricular aneurysms in a Japanese woman. Mil Med. 1999;164:448–50.
- 21. Chesler E, Joffe N, Schamroth L, et al. Annular subvalvular left ventricular aneurysms in the South African Bantu. Circulation. 1965;32:43–51.
- 22. Molina GR, Zakzuk SA, Vieira M. Idiopathic left ventricle aneurysm. Arq Bras Cardiol: imagem cardiovasc. 2014;27:105-8.
- 23. Bouramoue C, Nkoua JL, Gombet T, et al. Idiopathic subvalvular aneurysm of the left ventricle. Anatomical, clinical and developmental characteristics. Apropos of 13 cases. Ann Cardiol Angeiol (Paris). 1995;44:7–13.
- 24. Rimailho A, Cabrol C, Soyer R, et al. Idiopathic aneurysm of the left ventricle. Apropos of 4 cases operated on with success. Arch Mal Coeur Vaiss. 1981;74:443–51.
- **25.** Stanton MS, Zipes DP. Modulation of drug effects by regional sympathetic denervation and supersensitivity. Circulation. 1991;84:1709–14.
- **26.** Chimenti C, Calabrese F, Thiene G, et al. Inflammatory left ventricular microaneurysms as a cause of apparently idiopathic ventricular tachyarrhythmias. Circulation. 2001;104:168–73.
- 27. Buck T, Hunold P, Wentz KU, et al. Tomographic threedimensional echocardiographic determination of chamber size and systolic function in patients with left ventricular aneurysm: comparison to magnetic resonance imaging, cineventriculography, and two-dimensional echocardiography. Circulation. 1997;96:4286–97.
- **28.** Zoffoli G, Mangino D, Venturini A, et al. Diagnosing left ventricular aneurysm from pseudo-aneurysm: a case report and a review in literature. J Cardiothorac Surg. 2009;4:11.
- **29.** Konen E, Merchant N, Gutierrez C, et al. True versus false left ventricular aneurysm: differentiation with MR imaging initial experience. Radiology. 2005;236:65–70.
- **30.** Kumbasar B, Wu KC, Kamel IR, et al. Left ventricular true aneurysm: diagnosis of myocardial viability shown on MR. Am J Roentgenology. 2002;179:472–4.
- 31. Higgins CB, Lipton MJ, Johnson AD, et al. False aneurysm of the left ventricle: identification of distinctive clinical, radiographic and angiographic diagnosis. Radiology. 1978;127:21–7.
- Spindola-Franco H, Kronacher N. Pseudoaneurysm of the left ventricle: radiographic and angiocardiographic diagnosis. Radiology. 1978;127:29–34.
- **33.** Mickleborough LL, Merchant N, Provost Y, et al. Ventricular reconstruction for ischemic cardiomyopathy. Ann Thorac Surg. 2003;75:S6–12.
- 34. Huther J, Doenst T, Nitzsche S, et al. Cardiac magnetic resonance imaging for the assessment of ventricular function, geometry, and viability before and after surgical ventricular reconstruction. J Thorac Cardiovasc Surg. 2011;142:1515–22.
- **35.** Mestroni L, Morgera T, Miani D, et al. Idiopathic left ventricular aneurysm: a clinical and pathological study of a new entity in the spectrum of cardiomyopathies. Postgrad Med J. 1994;70:S13-20.
- **36.** Ouyang F, Antz M, Deger FT, et al. An underrecognized subepicardial reentrant ventricular tachycardia attributable to left ventricular aneurysm in patients with normal coronary arteriograms. Circulation. 2003;107:2702–9.
- Rajasinghe HA, Lorenz HP, Longaker MT, et al. Arrhythmogenic ventricular aneurysms unrelated to coronary artery disease. Ann Thorac Surg. 1995;59:1079–84.