

Revista Portuguesa de Cardiologia Portuguese Journal of Cardiology www.revportcardiol.org IMAGE IN CARDIOLOGY

# Isolated right atrial infarction from occluded non-dominant right coronary artery



## Enfarte isolado da aurícula direita resultante da oclusão duma coronária direita não dominante

Konstantinos Marmagkiolis<sup>a,\*</sup>, Abdul Hakeem<sup>b</sup>, Mehmet Cilingiroglu<sup>c</sup>

<sup>a</sup> Citizens Memorial Hospital Heart and Vascular Institute, Bolivar, United States

<sup>b</sup> University of Arkansas for Medical Sciences, Little Rock, United States

<sup>c</sup> Arkansas Heart Hospital, Little Rock, United States

Received 10 July 2013; accepted 17 July 2013

A 69-year-old man with a history of tobacco abuse was referred to our hospital with 3/10 chest pain for 12 hours, a normal ECG (Figure 1A) and a slight increase in cardiac enzymes. En route, he developed palpitations without increase in chest pain. On arrival his ECG showed atrial fibrillation with a ventricular response of 160 bpm (Figure 1B). After one hour on intravenous diltiazem infusion he converted to a junctional rhythm at 30–50 bpm with resolution of symptoms (Figure 1C). Cardiac catheterization with temporary pacemaker back-up revealed an occluded small non-dominant right coronary artery with mild left coronary atherosclerosis and collaterals to the right system (Figure 1D). Two-dimensional echocardiography revealed normal left and right ventricular function with a dilated right atrium (Figure 1E). Due to persistence of the junctional rhythm a dual chamber pacemaker was implanted. Positioning of the atrial lead in ten different right atrial positions at high amplitude revealed absence of atrial electrical activity. This was thought to be secondary to right atrial stunning or infarction. The right atrial lead was left in place and the pacemaker was set in VVI mode.

Right atrial infarction is a rare entity which is commonly overshadowed by inferior or right ventricular infarction and is usually diagnosed on autopsy.<sup>1-3</sup> In our case, occlusion of a small non-dominant right coronary artery resulted in isolated right atrial infarction with chamber dilation, loss of electrical activity and junctional escape rhythm, and preserved biventricular function.

\* Corresponding author.

2174-2049/\$ - see front matter © 2013 Sociedade Portuguesa de Cardiologia. Published by Elsevier España, S.L. All rights reserved.

E-mail address: c.marmagiolis@gmail.com (K. Marmagkiolis).

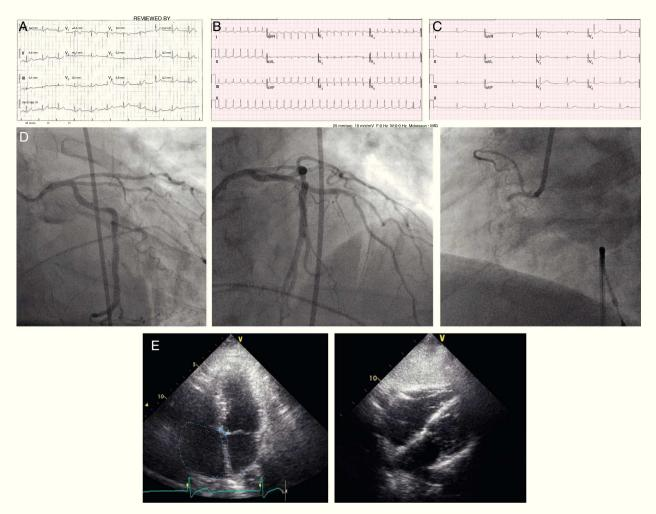

**Figure 1** Right atrial infarction: initial ECG with chest pain (A), with palpitations (B) and after intravenous diltiazem (C). Coronary angiogram (D) and transthoracic echocardiogram (E).

### Ethical disclosures

**Protection of human and animal subjects.** The authors declare that no experiments were performed on humans or animals for this study.

**Confidentiality of data.** The authors declare that no patient data appear in this article.

**Right to privacy and informed consent.** The authors declare that no patient data appear in this article.

### **Conflicts of interest**

The authors have no conflicts of interest to declare.

#### References

- 1. Shakir DK, Arafa SO. Right atrial infarction, atrial arrhythmia and inferior myocardial infarction form a missed triad: a case report and review of the literature. Can J Cardiol. 2007;23(12): 995–7.
- 2. Liu CK, Greenspan G, Piccirillo RT. Atrial infarction of the heart. Circulation. 1961;23:331-8.
- Hurley RW, Subramanian R, Rahko PS, et al. Isolated right atrial infarction with rupture. N Engl J Med. 1990;322(22): 1611.