

IMAGE IN CARDIOLOGY





Causa inesperada de disfunção sistólica em octogenária

Tiago Pereira-da-Silva*, Ana Galrinho, Luísa Branco, Eduardo Antunes, Rui Cruz Ferreira

Serviço de Cardiologia, Hospital de Santa Marta, Centro Hospitalar de Lisboa Central, EPE, Lisboa, Portugal

Received 15 August 2012; accepted 11 October 2012 Available online 19 April 2013

Case report

An 82-year-old woman with a history of mild hypertension reported fatigue on strenuous exertion since adolescence that was not investigated. The fatigue had worsened progressively until it was triggered by minimal exertion over the previous year.

Echocardiography performed at another center revealed a dilated left ventricle with non-hypertrophied walls, global systolic dysfunction (ejection fraction 37%) but no wall motion abnormalities, mild mitral regurgitation and left atrial dilatation. She also presented moderate tricuspid regurgitation, moderate pulmonary hypertension (estimated at 49 mmHg) and marked dilatation of the pulmonary artery (47 mm).

The patient was referred to our department to exclude ischemic etiology; cardiac catheterization showed no apparent coronary disease.

A grade II/VI systolic-diastolic murmur was audible at the upper left sternal border that was not explained by previous studies. Transthoracic echocardiography was repeated (Figure 1), which confirmed the previous findings, but also showed continuous turbulent flow at the level of the pulmonary artery bifurcation, from the aorta towards the trunk and right branch of the pulmonary artery; it was also visible

* Please cite this article as: Pereira-da-Silva T, et al. Causa inesperada de disfunção sistólica em octogenária. Rev Port Cardiol. 2013. http://dx.doi.org/10.1016/j.repc.2012.10.007.

* Corresponding author.

E-mail address: tiagopsilva@sapo.pt (T. Pereira-da-Silva).

in suprasternal view (Figures 2-4). A diagnosis was made of patent ductus arteriosus (PDA).

In view of the patient's age, it was decided to optimize medical therapy. Her condition improved and she now has fatigue on moderate exertion.

This case of PDA is unusual for being diagnosed so late in life. The patient's left ventricular dysfunction was probably due to increased flow caused by the PDA, which was the only pathological condition identified apart from mild hypertension. The elevated pulmonary artery pressure resulting from the PDA probably reduced the shunt, which is now weak and turbulent.

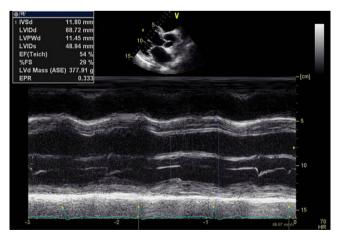

Figure 1 M-mode echocardiogram, left parasternal long-axis view, showing dilated left ventricle with end-diastolic diameter of 69 mm and end-systolic diameter of 49 mm.

2174-2049/\$ - see front matter © 2012 Sociedade Portuguesa de Cardiologia. Published by Elsevier España, S.L. All rights reserved.

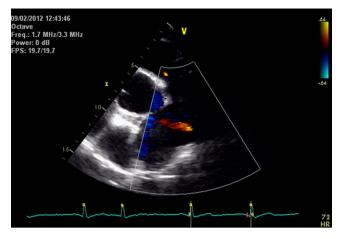

Figure 2 Color Doppler echocardiogram, left parasternal short-axis view, showing dilated pulmonary artery and flow from aorta to pulmonary artery.

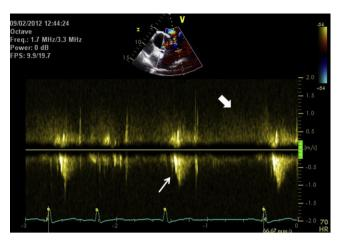

Figure 4 Echocardiogram, left parasternal short-axis view at the pulmonary valve level. Pulsed Doppler study immediately distal to the pulmonary valve guided by color Doppler (above), showing systolic flow through the pulmonary valve (narrow arrow) against a background of systolic-diastolic flow from aorta to pulmonary artery (wide arrow).

Ethical responsibilities

Protection of human and animal subjects. The authors declare that the procedures followed were in accordance with the regulations of the relevant clinical research ethics committee and with those of the Code of Ethics of the World Medical Association (Declaration of Helsinki).

Confidentiality of data. The authors declare that they have followed the protocols of their work center on the publication of patient data and that all the patients included in the study received sufficient information and gave their written informed consent to participate in the study.

Right to privacy and informed consent. The authors have obtained the written informed consent of the patients or subjects mentioned in the article. The corresponding author is in possession of this document.

Conflicts of interest

The authors have no conflicts of interest to declare.

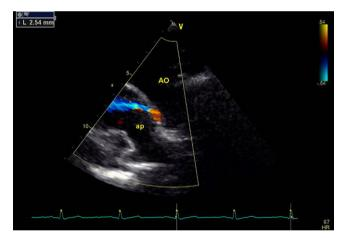

Figure 3 Color Doppler echocardiogram, suprasternal view, showing flow from aorta to pulmonary artery. AO: aorta; ap: pulmonary artery.