



CASE REPORT

**Quadricuspid aortic valve with a hidden left ostium:  
Case report and literature review**



Filipe R. Soares\*, Carlos Branco, Gonçalo F. Coutinho, David Prieto, Manuel J. Antunes

Center of Cardiothoracic Surgery, University Hospital and Medical School, Coimbra, Portugal

Received 29 October 2017; accepted 8 April 2018  
Available online 10 December 2020

**KEYWORDS**

Quadricuspid aortic valve;  
Aortic valve replacement;  
Congenital heart disease

**Abstract** Quadricuspid aortic valve (QAV) is a rare congenital condition that frequently progresses to aortic regurgitation with clinical impact in adulthood. Surgical treatment is required in the fifth to sixth decade of life in about one fifth of patients.

We describe the case of a 64-year-old woman with regular cardiological follow-up for severe aortic valve regurgitation who had suffered recent clinical and echocardiographic deterioration. Conventional open surgery was indicated. During the procedure, a QAV with leaflet retraction and central orifice was observed. The aortic valve was successfully replaced.

© 2020 Sociedade Portuguesa de Cardiologia. Published by Elsevier España, S.L.U. This is an open access article under the CC BY-NC-ND license (<http://creativecommons.org/licenses/by-nc-nd/4.0/>).

**PALAVRAS-CHAVE**

Válvula aórtica quadricúspide;  
Substituição valvular aórtica;  
Doença cardíaca congénita

**Válvula aórtica quadricúspide com ostium coronário esquerdo oculto: caso clínico e revisão da literatura**

**Resumo** A válvula aórtica quadricúspide é uma malformação congênita rara. A progressão para insuficiência aórtica com significado clínico é frequente na idade adulta. O tratamento cirúrgico, quando indicado, tem habitualmente lugar por volta da quinta ou sexta décadas de vida em cerca de um quinto dos doentes.

Descrevemos o caso clínico de uma doente de 64 anos com diagnóstico de regurgitação valvular aórtica severa e deterioração clínica e ecocardiográfica, reunindo critérios para cirurgia convencional. Durante a cirurgia, observou-se uma válvula aórtica composta por quatro folhetos independentes, retraídos e com má coaptação central. O procedimento decorreu sem intercorrências.

© 2020 Sociedade Portuguesa de Cardiologia. Publicado por Elsevier España, S.L.U. Este é um artigo Open Access sob uma licença CC BY-NC-ND (<http://creativecommons.org/licenses/by-nc-nd/4.0/>).

\* Corresponding author.  
E-mail address: [filipe.srs@hotmail.pt](mailto:filipe.srs@hotmail.pt) (F.R. Soares).

## Case report

We report the case of a 64-year-old woman with regular cardiological follow-up for severe aortic valve regurgitation. She complained of fatigue and dyspnea with moderate exertion, dizziness and sporadic palpitations, with recent clinical (New York Heart Association functional class II-III) and echocardiographic deterioration. She had a previous history of hypertension, dyslipidemia, overweight, asthma and Sjögren syndrome, and was on diuretics, but with no previous hospitalizations for heart failure.

She was in sinus rhythm (~80 bpm) with a diastolic murmur at the apex. The chest X-ray was normal with preserved cardiothoracic index. The preoperative echocardiogram revealed slightly enlarged left chambers (left atrium 46 mm; left ventricular systolic/diastolic diameters 41/59 mm; interventricular septal systolic/diastolic dimensions 11/15 mm, respectively) and preserved contractility (ejection fraction 63%). The aortic valve had four leaflets with preserved opening (no transvalvular gradient was present) but poor coaptation causing severe aortic regurgitation (vena contracta 8 mm) (Figure 1 and Video 1). The ascending aorta measured 36 mm.

Cardiac catheterization revealed a slightly dilated ascending aorta (42 mm) and an incompetent aortic valve causing severe aortic regurgitation. No coronary or carotid disease was found.

The patient was operated electively. In the operating room, a concentrically hypertrophied left ventricle, dilated ascending aorta and fibrosed quadricuspid aortic valve (QAV) with leaflet retraction and a central orifice were observed (Figure 2). The supernumerary leaflet was the smallest and the others were of equal size. The left coronary ostium was tunneled under the commissure, which warranted special care in order to avoid damage during excision of the valve or obstruction by the prosthesis. Cardioplegia was delivered antegradely, directly in the coronary ostia. We also routinely use topical ice slush or cold saline solution as an adjuvant to

myocardial protection. A 21-mm St. Jude mechanical prosthesis was implanted and the surgery ended uneventfully. The predischarge echocardiogram showed preserved ejection fraction (50%) and the mechanical aortic valve with normal opening and no paravalvular leak. Transvalvular gradients (maximum/mean) were 22/12 mmHg. No other valve lesions or significant pericardial effusion were found. The patient was discharged on the fifth postoperative day.

## Discussion

Quadricuspid semilunar valves are rare, especially QAV, which is found in about 0.008% in autopsy series, 0.043% in echocardiogram findings and incidentally in 0.05-1% of patients undergoing surgery due to aortic regurgitation. In our experience, this is the second case in the last decade, in which we performed more than 4000 aortic valve procedures (0.0005%). This aortic valve morphology is less frequent than bicuspid (2%) and unicuspid valves.<sup>1</sup> Quadricuspid pulmonary valves are also uncommon, but usually function well.<sup>4</sup>

QAV is often dysfunctional, with clinical impact in adulthood, which suggests that the initial congenital size or shape anomalies are not severe, but degenerate and become symptomatic later. Thus, surgical treatment is usually required in the fifth to sixth decade of life in about one fifth of patients.<sup>1-3</sup> Tsang et al. described a group of 50 patients with echocardiographic diagnosis of QAV during a five-year follow-up period, during which only eight of them needed surgery.<sup>2</sup>

There is a slight male predominance (1.6:1). Pure aortic regurgitation is predominant (75%), due to fibrous thickening and incomplete coaptation. Mixed aortic valve disease occurs in 9% of cases and 16% are functionally normal.<sup>1</sup>

Hurwitz and Roberts classified seven types (A-G) of QAV according to the relative size of the cusps.<sup>3</sup> Later, Vali et al.<sup>4</sup> added an eighth type (H) (Figure 3). Types A, B and C comprise 85% of cases. Nakamura et al.<sup>6</sup> described a simpler classification using the supernumerary cusp position

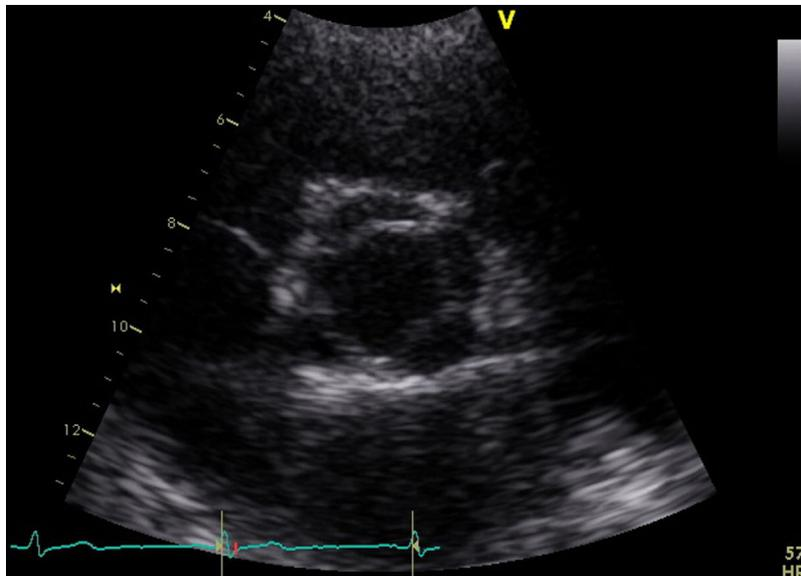

**Figure 1** Echocardiogram before surgery showing the open quadricuspid aortic valve.

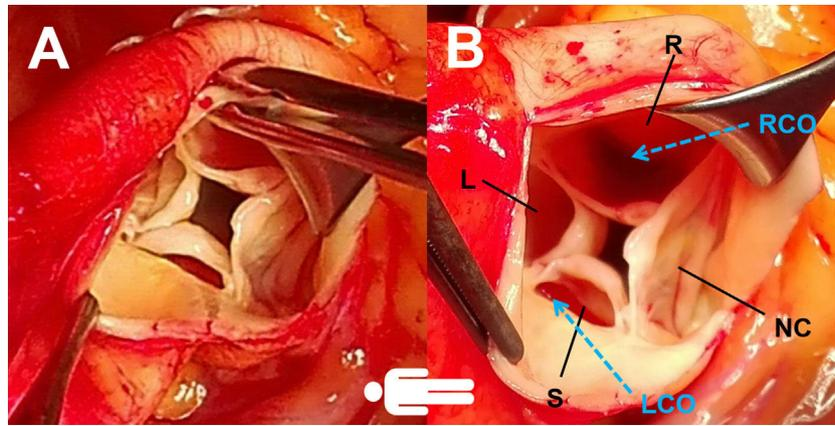

**Figure 2** Surgical photographs (A and B) clearly showing a four-cusp aortic valve, with poor central coaptation and two independent ostia. The supernumerary leaflet was the smallest and the others were of equal size (type B and III according to Hurwitz and Roberts<sup>3</sup> and Nakamura et al.’s<sup>6</sup> classifications, respectively). The left coronary ostium was close to and tunneled under the commissure. L: left coronary cusp; LCO: left coronary ostium; NC: non-coronary cusp; R: right coronary cusp; RCO: right coronary ostium; S: supernumerary cusp.

**Hurwitz and Roberts’ classification**



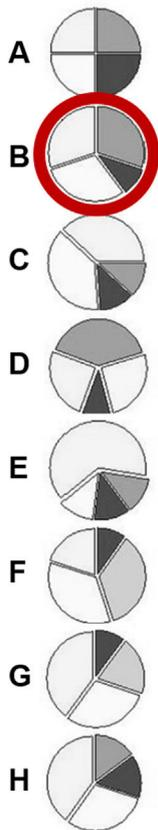

**Nakamura et al.’s classification**



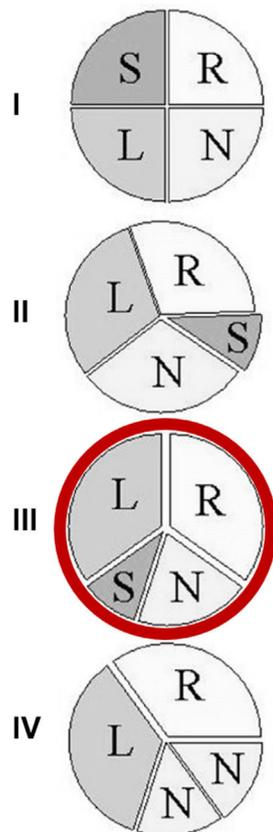

**Figure 3** Left: the seven (A-G) anatomic types of quadricuspid valves described by Hurwitz and Roberts. Type H was added later by Vali et al.<sup>5</sup>. The most common is type B and the rarest is type D. Right: the simplified classification of Nakamura et al., based on the position of the supernumerary cusp. L: left coronary cusp; N: non-coronary cusp; R: right coronary cusp; S: supernumerary cusp. Red circles identify the case presented in this report.

(I-IV) (Figure 3). No association between QAV morphology and severity of aortic regurgitation has been established.<sup>7</sup> According to Hurwitz and Roberts<sup>3</sup> and Nakamura et al.’s<sup>6</sup> classifications, our patient was a type B (three equal-sized and one smaller cusp) and type III, respectively. The smallest (and supernumerary) cusp was between the left and non-coronary cusps.

The embryological origin of QAV is uncertain, but the mechanisms involve aberrant septation of the conotruncus and leaflets.<sup>3</sup> Ostia and coronary artery anomalies are often present. The left ostium is most frequently displaced and surgeons should take this into account.<sup>8</sup> In our case, the left coronary ostium was close to and tunneled under the commissure, so that there was a risk of damage to it during valve excision and obstruction by the valve sewing cuff (Figure 2).

Table 1 presents an overview of surgical QAV cases reported in the literature, with ostia displacement or coronary abnormalities.

Other cardiac disorders that may be found together with QAV include enlargement of the ascending aorta, septal defects, patent ductus arteriosus, pulmonary stenosis, fenestrations of the sinus of Valsalva, tetralogy of Fallot, nonobstructive hypertrophic cardiomyopathy, subaortic stenosis, transposition of the great arteries and persistent left superior vena cava.<sup>2,7</sup>

Idrees et al.<sup>9</sup> described their surgical experience with 31 QAV patients over a 21-year period. They showed that pure aortic regurgitation is predominant and repair is feasible in some cases with good outcomes (only one reoperation was needed). Repair techniques include resection of the dysfunctional/accessory leaflet or plication and commissural closure (tricuspidization) and bicuspidization (commissuroplasty of two pairs of adjacent cusps, when there are two small cusps). A Ross procedure is also an option. However, most undergo aortic valve replacement.<sup>10</sup> There are few reports of quadricuspid valve repair and even fewer reporting long-term outcomes concerning the durability of repair in this context. It was for this reason that aortic valve replacement was performed in the present case.

**Table 1** Overview of reported surgical quadricuspid aortic valve cases with coronary abnormalities.

Study	n	Age	Gender	Type of QAV <sup>a</sup>	Indication for surgery	Ostia or coronary abnormalities	Type of surgery and technical implications
Holm et al. <sup>11</sup>	1	44 y	F	A	Severe AR	LCA ostium unusually low in the aortic root near the posterior margin of the left coronary cusp	Replacement with a low-profile mechanical prosthesis in order to avoid interference with the low ostium
Mutsuga et al. <sup>12</sup>	1	10 y	F	C	MI due to occlusion of LCA ostium	Emergency surgery showed a QAV with a small left-side cusp partially adhering to the aortic wall, blocking blood flow to the LCA	Resection of the small cusp adhering to the wall The discrepancy in the size of the cusps and MI forced aortic valve replacement
Wang et al. <sup>13</sup>	1	53 y	M	A	Severe AR	Ostia of LAD and RCA were juxtaposed at the right coronary sinus LAD coursed between the aortic root and the RVOT. The LCx originated from the proximal segment of the RCA, coursing posterior to the aortic root, and then into the atrioventricular groove	NA
Okamoto et al. <sup>14</sup>	1	68 y	F	B	Giant coronary artery aneurysm; mild AR	Giant coronary artery aneurysm and pulmonary artery fistulas extending from the LCA and RCA	Resection of the aneurysm and aortocoronary bypass with LIMA; the valve was not approached
Hayakawa et al. <sup>15</sup>	1	70 y	M	B	Severe AR	Origin of the RCA near the commissure between left and right coronary cusps	Replacement by bioprosthesis
Idrees et al. <sup>9</sup>	3	NA	NA	NA	Severe aortic valve disease (and root dilatation)	Partial occlusion of the ostium by the commissure (n=2); LCA arising from the noncoronary sinus (n=1)	Partial occlusion corrected by valve repair; displaced ostium was implanted as a button in the native position during root replacement
Tsang et al. <sup>4</sup>	1	16 y	NA	NA	Occlusion of the left coronary ostium; mild to moderate AR	Occlusion of the LCA ostium by a small fourth cusp and collateralization by the RCA	Excision of the obstructive cusp and suspension of the others; reperfusion by the LCA was documented postoperatively
Gupta et al. <sup>8</sup>	1	64 y	F	A	Severe AR	Two LCA ostia due to early bifurcation of LCA; both were located very close to the commissures	Replacement by bioprosthesis

**Table 1** (Continued)

Study	n	Age	Gender	Type of QAV <sup>a</sup>	Indication for surgery	Ostia or coronary abnormalities	Type of surgery and technical implications
Kim et al. <sup>16</sup>	1	56 y	F	A	Severe AR	Single oval ostium due to both coronary arteries arising in the left coronary sinus	Replacement by mechanical prosthesis
Harada et al. <sup>17</sup>	1	4 m	M	NA	Poor cardiac function (LVEF <20%); mild AR	LCA ostium located below commissure between two noncoronary cusps, creating an ostial obstruction as a membrane with two tiny holes; poor right collateral vessels	Native LCA ostium below commissure was closed and translocated above, using a pericardial patch
Das et al. <sup>18</sup>	1	27 y	M	B	Severe AR	RCA ostium located near the accessory fourth cusp	Replacement by mechanical prosthesis

<sup>a</sup> According to Hurwitz and Roberts' classification.<sup>3</sup>

AR: aortic regurgitation; AS: aortic stenosis; LAD: left anterior descending coronary artery; LCA: left coronary artery; LCx: left circumflex coronary artery; LIMA: left internal mammary artery; LVEF: left ventricular ejection fraction; m: months; MI: myocardial infarction; NA: not available; QAV: quadricuspid aortic valve; RCA: right coronary artery; RVOT: right ventricular outflow tract; y: years.

Infective endocarditis is found in 1.4% of cases. It is not clear whether QAV increases the risk of infection in the same way as is observed in bicuspid valves.<sup>1</sup> It is thought that when the valve has four equal cusps, the risk of endocarditis is low due to the symmetry, reducing flow disturbance.

## Conflicts of interest

The authors have no conflicts of interest to declare.

## Appendix A. Supplementary material

Supplementary material associated with this article can be found in the online version at [doi:10.1016/j.repc.2018.04.012](https://doi.org/10.1016/j.repc.2018.04.012).

## References

- Malviya A, Kumar P, Ashwin, et al. Quadricuspid aortic valve – a case report and literature review. *Egypt Heart J.* 2016;68:271–5.
- Yuan SM, Yan SL. Quadricuspid aortic valve: a case report. *Cor et Vasa.* 2016, <http://dx.doi.org/10.1016/j.crvasa.2016.03.001>.
- Hurwitz LE, Roberts WC. Quadricuspid semilunar valve. *Am J Cardiol.* 1973;31:623–6.
- Tsang MYC, Abudiab MM, Ammash NM, et al. Quadricuspid aortic valve characteristics associated structural cardiovascular abnormalities, and clinical outcomes. *Circulation.* 2016;133:312–9.
- Vali Y, Rajendra R, Nishtar S. A previously undescribed type of quadricuspid aortic valve: type H. *J Heart Valve Dis.* 2010;19:792–3.
- Nakamura Y, Taniguchi I, Saiki M, et al. Quadricuspid aortic valve associated with aortic stenosis and regurgitation. *Jpn J Thorac Cardiovasc Surg.* 2001;49:714–6.
- Yuan S-M. Quadricuspid aortic valve: a comprehensive review. *Braz J Cardiovasc Surg.* 2016;31:454–60.
- Gupta A, Chauhan S, Anand A, et al. Aortic insufficiency in a patient with a quadricuspid aortic valve and abnormal left coronary ostium. *J Pract Cardiovasc Sci.* 2016;2:61–2.
- Idrees JJ, Roselli EE, Arafat A, et al. Outcomes after repair or replacement of dysfunctional quadricuspid aortic valve. *J Thorac Cardiovasc Surg.* 2015;150:79–82.
- Yamanaka K, Okada K, Okita Y. Aortic root replacement with a valve-sparing technique for quadricuspid aortic valve. *Eur J Cardiothorac Surg.* 2015;47:741–3.
- Holm H, Jacobson S, Reul GJ, et al. Quadricuspid aortic valve. *Tex Heart Inst J.* 2004;31:450–1.
- Mutsuga M, Tamaki S, Yokoyama Y, et al. Acute occlusion of left coronary ostium associated with congenital quadricuspid aortic valve. *Ann Thorac Surg.* 2005 May;79:1760–1.
- Wang N, Zhang C, Zhang Z, et al. Quadricuspid aortic valve with anomalous coronary artery: comprehensive evaluation with multidetector computed tomography. *Tex Heart Inst J.* 2012;39:303–5.
- Okamoto M, Tomomori S, Kinoshita H, et al. An extremely large coronary aneurysm associated with a quadricuspid aortic valve in an adult patient. *Intern Med.* 2013;52:237–41.
- Hayakawa M, Asai T, Kinoshita T, et al. Quadricuspid aortic valve: a report on a 10-year case series and literature review. *Ann Thorac Cardiovasc Surg.* 2014;20:941–4.
- Kim DY, Kim HW. Single coronary ostium in a patient with quadricuspid aortic valve combined with aneurysmal ascending aortic dilatation. *J Cardiothorac Surg.* 2017;12:59.
- Harada T, Fukae K, Ando Y. Surgical repair of ostial obstruction of the coronary artery for quadricuspid aortic valve in an infant. *Interact Cardiovasc Thorac Surg.* 2017;24:634–5.
- Das A, Singh U, Rajashekar P. Quadricuspid aortic valve: a rare intraoperative diagnosis by transesophageal echocardiography. *Ann Card Anaesth.* 2018;21:95–6.