

Revista Portuguesa de **Cardiologia**Portuguese Journal of **Cardiology**



www.revportcardiol.org

IMAGE IN CARDIOLOGY

Assessment of interrupted aortic arch with magnetic resonance angiography



A avaliação do arco aórtico interrompido por angiografia com ressonância magnética

Fahri Halit Besir^{a,*}, Yasemin Turker^b, Yasin Turker^c, Omer Onbas^a

- ^a Duzce University School of Medicine, Department of Radiology, Duzce, Turkey
- ^b Duzce Family Medicine Center, Duzce, Turkey
- ^c Duzce University, Medicine School, Department of Cardiology, Duzce, Turkey

Received 7 March 2014; accepted 1 April 2014 Available online 11 November 2014

A 22-year-old man was referred to our cardiology department for investigation of hypertension. At presentation his blood pressure was 170/100 mmHg in both arms, and heart rate was 74 beats/min. The pulses were equal over both upper extremities, but bilateral femoral and popliteal pulses were extremely weak and the dorsalis pedis and anterior tibial pulses were not palpable. His past history was unremarkable except for hypertension. There was a II/VI systolic ejection murmur in the left second intercostal area and left scapular region in the back. Transthoracic echocardiography showed concentric left ventricular hypertrophy with normal ventricular function. Magnetic resonance (MR) angiography showed interruption of the descending aorta after the branching of the left subclavian artery (Figure 1). Dilated intercostal, intramammary and thoracodorsal arteries with

accompanying anastomosis between the intercostal and thoracodorsal arteries were observed (Figure 2).

Interrupted aortic arch is defined as a complete luminal and anatomic discontinuity between the ascending and descending aorta. It is a rare and severe congenital heart defect with a very poor prognosis without surgical treatment. Conventional angiography is considered the gold standard and is frequently used in vascular imaging. However, MR imaging with excellent anatomic and functional capabilities can be performed easily, and with advances in imaging technology, acquiring information comparable to that of conventional angiography has become feasible. MR can also be used to assess the vascular anatomy from several views with maximum intensity projection reconstructions.

E-mail address: drfhbesir@gmail.com (F.H. Besir).

^{*} Corresponding author.

742 F.H. Besir et al.

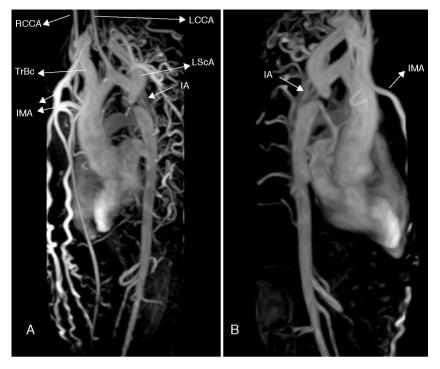

Figure 1 Three-dimensional volume rendering magnetic resonance angiography images: (A) left posterior oblique view and (B) right posterior oblique view, showing interruption of the descending aorta after the branching of the left subclavian artery. IA: interrupted aorta; IMA: internal mammary artery; LCCA: left common carotid artery; LSCA: left subclavian artery; RCCA: right common carotid artery; TrBc: truncus brachiocephalicus.

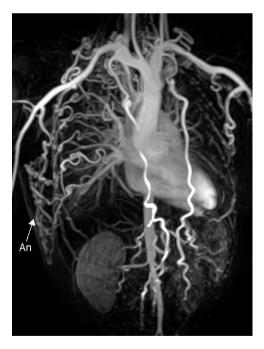

Figure 2 Three-dimensional volume rendering magnetic resonance angiography images, anterior coronal view, showing dilated intercostal, intramammary and thoracodorsal arteries with accompanying anastomosis between thoracodorsal artery branches and intercostal arteries. An: anastomosis.

Ethical disclosures

Protection of human and animal subjects. The authors declare that no experiments were performed on humans or animals for this study.

Confidentiality of data. The authors declare that no patient data appear in this article.

Right to privacy and informed consent. The authors declare that no patient data appear in this article.

Conflicts of interest

The authors have no conflicts of interest to declare.