

Revista Portuguesa de Cardiologia Portuguese Journal of Cardiology www.revportcardiol.org



IMAGE IN CARDIOLOGY

Pericardial hematoma after blunt chest trauma

Hematoma pericárdico após trauma torácico fechado

María Martín^{a,*}, Elena Santamarta^b, Cecilia Corros^a, Eva M. Benito^a, Diego León^a, Antonio Saiz^b

Received 19 February 2012; accepted 20 February 2012 Available online 24 July 2012

As previously described, bleeding into the pericardium after a blunt chest trauma can initiate a process of inflammation, calcification and scarring that can eventually result in constrictive pericarditis.

We present the case of a 36-year-old man who was referred to our hospital from another institution for cardiac MRI study with echocardiographic suspicion of constrictive pericarditis.

He had suffered a blunt chest trauma several months before while working. At that time, echocardiographic analysis revealed a moderate pericardial effusion which was treated with anti-inflammatory drugs. His clinical evolution was good but echocardiographic study revealed signs of constriction. Cardiac MRI was performed 11 months after the chest trauma and revealed an intrapericardial diaphragmatic mass which was compatible with an organized pericardial hematoma (Figure 1, panels A and B, arrows) with no signs of pericardial constriction. As the patient was asymptomatic, it was decided to perform periodic follow-up only.

Control cardiac MRI 18 months later (Figure 1, panels C and D) revealed considerable improvement, with complete resolution of the hematoma and with slight pericardial thickening as a residual lesion.

E-mail address: mmartinf7@hotmail.com (M. Martín).

^a Area del Corazón Hospital Universitario Central de Asturias, Oviedo, Spain

^b Servicio de Radiodiagnóstico Hospital Universitario Central de Asturias, Oviedo, Spain

^{*} Corresponding author.

624 M. Martín et al.

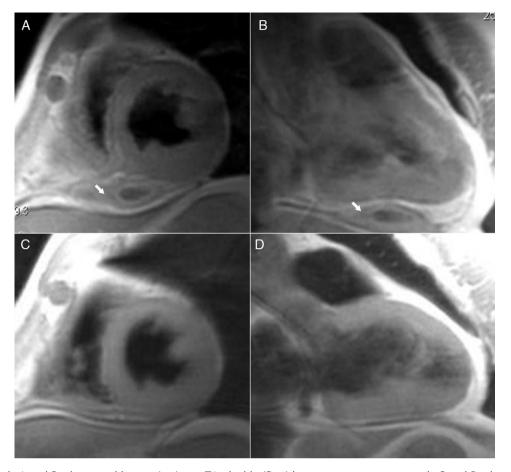

Figure 1 Panels A and B: short- and long-axis views, T1: double IR with contrast sequence; panels C and D: short- and long-axis views, T1: double IR with contrast sequence.

This is a case of transient pericardial hematoma after blunt chest trauma with satisfactory resolution. Cardiac MRI is a good technique for diagnosis and follow-up of this uncommon entity.

Conflicts of interest

The authors have no conflicts of interest to declare.