

CASE REPORT

Renal artery aneurysm: An endovascular treatment for a rare cause of hypertension

Nádia Moreira^{a,*}, Mariano Pêgo^a, Vítor Carvalheiro^b, Alfredo Agostinho^b,
Paulo Donato^b, João Pego^c, Maria João Ferreira^a, Luís Providência^a

^a Serviço de Cardiologia, Hospitais da Universidade de Coimbra, Coimbra, Portugal

^b Serviço de Imagiologia, Hospitais da Universidade de Coimbra, Coimbra, Portugal

^c Serviço de Patologia Clínica, Hospitais da Universidade de Coimbra, Coimbra, Portugal

Received 5 October 2011; accepted 3 February 2012

Available online 11 September 2012

KEYWORDS

Renovascular hypertension;
Renal artery aneurysm;
Endovascular repair;
Renal stent

PALAVRAS-CHAVE

Hipertensão renovascular;
Aneurisma da artéria renal;
Tratamento endovascular;
Stent renal

Abstract Renal artery aneurysms are a rare cause of secondary hypertension. Endovascular treatment with a polytetrafluoroethylene (PTFE)-coated stent can exclude aneurysms and treat hypertension. We report the case of a 23-year-old man with hypertension diagnosed three years earlier and in whom renal angiography revealed three aneurysms involving the right renal artery. A covered stent was implanted, resulting in successful exclusion of the aneurysm. Ten months after the procedure the patient is asymptomatic and with normal blood pressure without antihypertensive therapy.

© 2011 Sociedade Portuguesa de Cardiologia Published by Elsevier España, S.L. All rights reserved.

Aneurisma da artéria renal – tratamento endovascular para uma causa rara de hipertensão

Resumo Os aneurismas da artéria renal representam uma causa rara de hipertensão secundária. O tratamento endovascular com *stent* revestido por politetrafluoretileno (PTFE) consiste numa abordagem que permite excluir os aneurismas e tratar a hipertensão. Apresentamos o caso de um jovem de 23 anos, com o diagnóstico de hipertensão há três anos e cuja angiografia renal mostrou três aneurismas na dependência da artéria renal direita. Procedeu-se à implantação de um *stent* revestido por PTFE com a exclusão bem sucedida dos aneurismas. Dez meses após o procedimento o doente está assintomático e com valores normais de tensão arterial sem terapêutica anti hipertensora.

© 2011 Sociedade Portuguesa de Cardiologia. Publicado por Elsevier España, S.L. Todos os direitos reservados.

Introduction

Hypertension is the most prevalent risk factor for cardiovascular disease and is frequently poorly controlled. Despite

* Corresponding author.

E-mail address: nadia.moreira5@gmail.com (N. Moreira).

the long list of causes for hypertension, in about 90% of cases the etiology is unknown. However, the prevalence of secondary hypertension is increasing with improved methods of diagnosis.¹ Renal artery aneurysms (RAAs) are found at 0.3–0.7% of autopsies and in up to 1% of renal arteriographic procedures.² Fibromuscular dysplasia, degenerative aneurysms, vasculitis and trauma are the most frequent causes. These aneurysms have a female predilection. RAAs are associated with hypertension in up to 73% of cases.³ Hypotheses on the pathophysiological basis of hypertension include microembolization from the aneurysm, coexisting renal artery stenosis, compression or kinking of the renal artery or its branches, and turbulent flow.³

Management decisions should be based on patient age and gender, anticipated pregnancy, severity of hypertension and anatomic features of the aneurysm.⁴ Pregnant women, female patients of childbearing age, and patients with evidence of embolization are candidates for surgical or endovascular intervention.⁵ Other causes for such interventions are symptomatic aneurysms (flank pain, hypertension, hematuria), rapidly expanding aneurysms and those larger than 2 cm.⁶ The choice of treatment of RAAs is determined by the anatomic location of the aneurysm.⁵ Although stent grafts and stent-plus-coil embolization techniques are successful for most simple RAAs,⁷ complex aneurysms beyond the bifurcation of the main renal artery, or those involving major arterial branches, may require extracorporeal arterial reconstruction followed by autotransplantation.⁶

Case report

We describe the case of a 23-year-old Caucasian man diagnosed with hypertension three years previously and no other relevant personal or family history.

Non-invasive 24-hour blood pressure monitoring revealed stage I hypertension (mean daytime blood pressure 156/87 mmHg). Hormonal and imaging studies were also performed for etiologic diagnosis of his hypertension, as well as a captopril test, which was positive for renovascular hypertension. Following this result, renal angiography was performed, which revealed, bilaterally, two renal arteries, and in addition, to the right, depending on the superior artery, three saccular aneurysms 14 mm, 6 mm and 3.5 mm in size. The largest aneurysm appeared to compress the lower polar artery (Figure 1). The aneurysms were treated with placement of a polytetrafluoroethylene (PTFE)-coated stent, in order to prevent expansion and rupture of the aneurysms and to treat the hypertension. Digital subtraction angiography was performed using a right femoral approach. A 65 cm 4F sheath was introduced, and the right renal artery was engaged with a 4F Cobra catheter and a 0.014-inch hydrophilic guidewire. Aneurysm morphology was assessed using conventional angiography and flat-panel computed tomography. Stent diameter and length were determined from a three-dimensional flat-panel rotational angiography data set. After administration of 5000 IU of heparin, the aneurysm was crossed with the guidewire and catheter. The wire was exchanged through the same catheter with a 0.014-inch guidewire. Finally, a 6 × 22-mm covered Atrium stent was deployed, bridging the aneurysm and covering the artery, resulting in successful exclusion of the aneurysms



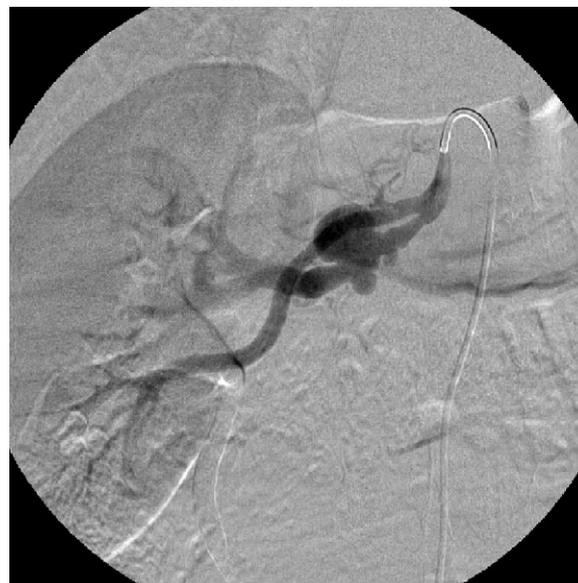

Figure 1 Right renal angiography before stent implantation showing two renal arteries and three saccular aneurysms in the superior artery.

(Figures 2 and 3). The patient was admitted the day before the procedure and was discharged the day after, medicated with 100 mg aspirin and 75 mg clopidogrel/day, as dual antiplatelet therapy. Ten months after the procedure the patient was asymptomatic, with normal blood pressure and without antihypertensive therapy.

Discussion

The development and wide dissemination of non-invasive imaging techniques has led to the diagnosis of an increasing number of new cases of secondary hypertension. Cases formerly designated as essential hypertension now have a

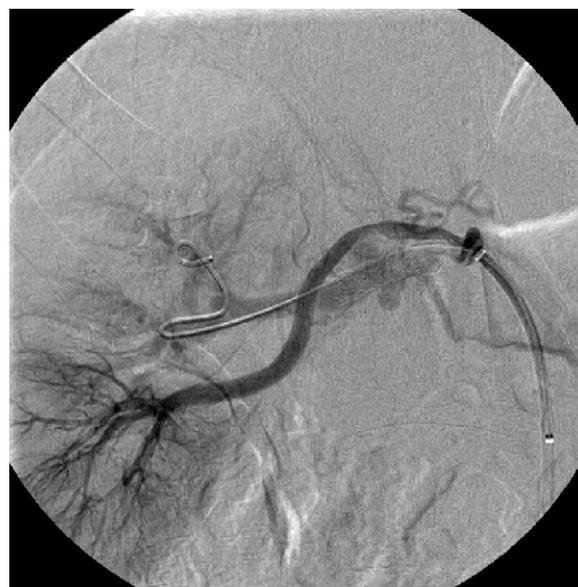

Figure 2 Right renal angiography after implantation of a 6 × 22-mm stent in the superior right renal artery.



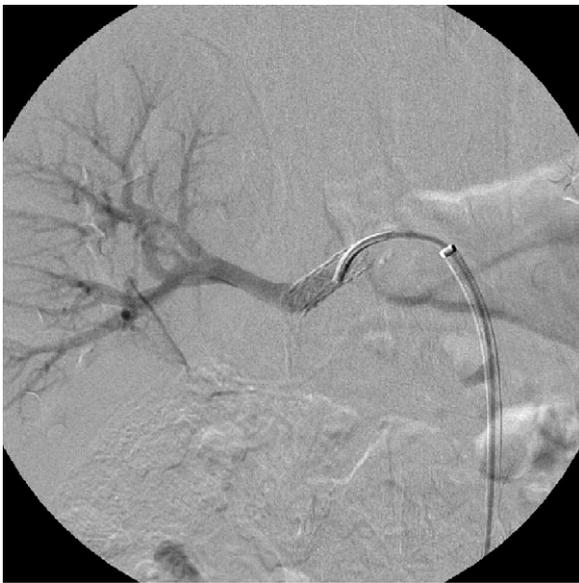

Figure 3 Selective right renal angiography after stent implantation in the superior right renal artery showing exclusion of the aneurysms.

specific diagnosis, often with the possibility of resolution, avoiding the effects of high blood pressure and the chronic use of antihypertensive therapy. The clinical relevance of incidentally discovered RAAs remains the subject of debate, with uncertainty regarding the threshold for intervention.⁸ However, there is a consensus that repair should be performed in pregnant women or those of childbearing age, in cases with evidence of embolization,⁵ in symptomatic aneurysms (flank pain, hypertension, hematuria), and in rapidly expanding aneurysms and those larger than 2 cm.⁶ The case described concerns a young male diagnosed with hypertension three years earlier and under antihypertensive therapy. English et al. reported the surgical outcome of 62 patients treated for RAAs, 89% of whom had hypertension; most of these (75%) experienced beneficial blood pressure response in a mean follow-up of 48 months after RAA repair, including 21% who became normotensive off all medications.⁴ Other surgical series report similar rates of improvement in hypertension following RAA treatment in conjunction with fewer antihypertensive medications.^{3,9} Due to the clinical repercussions of aneurysms in this patient and the expected benefits of the intervention, there was no doubt regarding the need for treatment, leading to a multidisciplinary discussion on the best form of approach. Three general approaches have been described for RAA treatment: (1) surgery with either *in situ* aneurysmectomy and bypass with an autologous conduit, or nephrectomy⁹; (2) transcatheter embolization⁵; or (3) endovascular exclusion by stent graft.^{10,11} The angiographic pattern of RAAs and their feeding artery or arteries help to determine the optimal method of treatment. Three main types of RAAs are described: saccular RAAs arising from either the main renal artery or a large segmental branch (type 1), which are the most common; fusiform aneurysms (type 2); and intralobar aneurysms (type 3), which arise from small segmental arteries that supply a limited portion of the renal parenchyma.¹⁰ Type 1 RAAs can be successfully treated

with stent graft implantation; type 2 are best treated by a surgical approach, while type 3 may be treated with catheter-directed embolization using microcoils.¹⁰ However, morbidity and long recovery periods persist in cases of open surgical repair, and aortorenal bypass occlusions and unplanned nephrectomies occur even in the largest series. Additionally, some patients may not be candidates for surgical repair because of comorbidities that preclude surgery or because of complex aneurysm morphology or location.⁸ Recently, laparoscopic surgery has been proposed as a minimally invasive alternative to open surgical RAA repair.¹² The percutaneous treatment of RAAs with covered stents, increasingly accepted as safe and effective, also offers several advantages compared to traditional surgical therapy due to its minimally invasive nature; it may be a safe therapeutic alternative to surgery in cases with an appropriate artery caliber proximal and distal to the aneurysm, and with the aneurysm neck not located close to a branching point of the renal artery. The treatment of RAAs with covered stents has some limitations because of the inflexibility of the devices, preventing application in small and tortuous vessels, and due to the risk of thrombosis and stenosis.⁸ Different embolic techniques (such as selective coil embolization), remodeling techniques (including balloon and stent-assisted coiling), and embolization with liquid embolic agents (such as glue or onyx) exist and in selected patients represent the first-line treatment option for RAAs. However, in these techniques also it is sometimes necessary to perform a parent-vessel occlusion to treat the aneurysm with some degree of renal parenchyma compromise.⁸

In the case presented, a multidisciplinary consensus led to a conservative approach with implantation of a PTFE-coated stent in which the aneurysms involved a large-caliber vessel, the aneurysms were easily accessible, and there were no collateral vessels of significant size in the area of deployment of the stent. On the other hand, coil embolization of an important vessel may result in non-target embolization or coil migration or delayed recanalization of the aneurysm. The risk of occlusion reinforces the importance of maintaining dual antiplatelet therapy.

The procedure was uneventful and the final images show the successful exclusion of the aneurysms. Ten months after the procedure, the absence of symptoms and normalization of blood pressure show the success of the intervention.

Conclusion

The endovascular approach has demonstrated safety and effectiveness in treating selected patients with renovascular hypertension. Due to low procedure-related mortality and morbidity, percutaneous renal interventions have been incorporated into common practice despite the lack of evidence from randomized studies to support their efficacy over the long term. The cases described in the literature indicate good prognosis in hypertension control and exclusion of aneurysms, and the present case demonstrates the efficacy and safety of the percutaneous approach in treating RAAs.

Conflicts of interest

The authors have no conflicts of interest to declare.

References

1. Kaplan Norman M, Victor Ronald G. Hypertension in the population at large. In: Kaplan Norman M, Victor Ronald G, editors. *Kaplan's Clinical Hypertension*, vol. 1. Baltimore: Lippincott Williams & Wilkins; 2009. p. 14–5.
2. Tham G, Ekelund L, Herrlin K, et al. Renal artery aneurysms: natural history and prognosis. *Ann Surg*. 1983;197:348–52.
3. Henke PK, Cardneau JD, Welling TH, et al. Renal artery aneurysms: a 35-year clinical experience with 252 aneurysms in 168 patients. *Ann Surg*. 2001;234:454–63.
4. English WP, Pearce JD, Craven TE, et al. Surgical management of renal artery aneurysms. *J Vasc Surg*. 2004;40:53–60.
5. Klein GE, Szolar DH, Breinl E, et al. Endovascular treatment of renal artery aneurysms with conventional non-detachable microcoils and Guglielmi detachable coils. *Br J Urol*. 1997;79:852–60.
6. Gallagher KA, Phelan MW, Stern T, et al. Repair of complex renal artery aneurysms by laparoscopic nephrectomy with ex vivo repair and autotransplantation. *J Vasc Surg*. 2008;48:1408–13.
7. Xiong J, Guo W, Liu X, et al. Renal artery aneurysm treatment with stent plus coil embolization. *Ann Vasc Surg*. 2010;24:695.e1–3.
8. Meyer C, Verrel F, Weyer G, et al. Endovascular management of complex renal artery aneurysms using the multilayer stent. *Cardiovasc Intervent Radiol*. 2011;34:637–41.
9. Bastounis E, Pikoulis E, Georgopoulos S, et al. Surgery for renal artery aneurysms: a combined series of two large centers. *Eur Urol*. 1998;33:22–7.
10. Rundback JH, Rizvi A, Rozenblit GN, et al. Percutaneous stent-graft management of renal artery aneurysms. *J Vasc Interv Radiol*. 2000;11:1189–93.
11. Malacrida G, Dalainas I, Medda M, et al. Endovascular treatment of a renal artery branch aneurysm. *Cardiovasc Intervent Radiol*. 2007;30:118–20.
12. Castillo OA, Peacock L, Diaz M, et al. Case report: laparoscopic repair of saccular renal-artery aneurysm. *J Endourol*. 2006;20:260–1.