

Revista Portuguesa de **Cardiologia**Portuguese Journal of **Cardiology**



www.revportcardiol.org

CASE REPORT

Mitral valve aneurysm: A serious complication of aortic valve endocarditis



Maria João Sousa*, Vasco Alves, Sofia Cabral, Nuno Antunes, Luís Sousa Pereira, Filomena Oliveira, João Silveira, Severo Torres

Serviço de Cardiologia, Centro Hospitalar do Porto, Porto, Portugal

Received 18 November 2015; accepted 6 February 2016

KEYWORDS

Mitral valve; Aneurysm; Aortic valve; Endocarditis; Echocardiography **Abstract** Mitral valve aneurysms are rare and occur most commonly in association with aortic valve endocarditis. Transesophageal echocardiography is the most sensitive imaging modality for the diagnosis of this entity and its potential complications, such as leaflet rupture and mitral regurgitation, which mandate prompt surgical intervention.

We present the case of a 70-year-old male patient with aortic valve endocarditis complicated with a ruptured aneurysm of the anterior mitral valve leaflet and associated severe mitral regurgitation, diagnosed by transesophageal echocardiography, with impressive images. We hypothesized that the aneurysm developed through direct extension of infection from the aortic valve or from a prolapsing aortic vegetation, with abscess formation and subsequent rupture and drainage. This case highlights the importance of appropriate imaging for early detection and timely surgical intervention (repair or replacement) to prevent fatal outcomes. © 2016 Sociedade Portuguesa de Cardiologia. Published by Elsevier España, S.L.U. All rights reserved.

PALAVRAS-CHAVE

Válvula mitral; Aneurisma; Válvula aórtica; Endocardite; Ecocardiografia

Aneurisma da válvula mitral: uma complicação grave da endocardite valvular aórtica

Resumo Os aneurismas da válvula mitral são raros e, habitualmente, encontram-se associados a endocardite da válvula aórtica. O ecocardiograma transesofágico é a modalidade imagiológica mais sensível para o diagnóstico desta entidade e das suas potenciais complicações, tais como perfuração e regurgitação mitral, que exigem intervenção cirúrgica urgente.

E-mail address: maria.sousa.101@sapo.pt (M.J. Sousa).

^{*} Corresponding author.

621.e2 M.J. Sousa et al.

Apresentamos o caso clínico de um doente de 70 anos, do sexo masculino, com endocardite da válvula aórtica complicada por aneurisma perfurado do folheto anterior da válvula mitral e regurgitação mitral grave associada, diagnosticada por ecocardiograma transesofágico com imagens muito ilustrativas. Admitimos como hipótese, mais provável, que o aneurisma se desenvolveu por extensão direta da infeção a partir da válvula aórtica ou do prolapso de uma vegetação aórtica, com formação de abcesso e subsequente rotura e drenagem. Este caso realça a importância das modalidades imagiológicas adequadas no diagnóstico precoce do aneurisma da válvula mitral e da intervenção cirúrgica atempada (plastia ou substituição) na prevenção de eventos fatais.

© 2016 Sociedade Portuguesa de Cardiologia. Publicado por Elsevier España, S.L.U. Todos os direitos reservados.

Case report

A 70-year-old male patient with type 2 diabetes mellitus and chronic hepatitis C virus infection presented to the emergency department with a four-month history of intermittent fever, night sweats, weight loss and progressive dyspnea. There was no past history of cardiovascular disease or illicit drug abuse. On physical examination, he was febrile (38.1 °C), his pulse was 124 bpm, blood pressure was 114/73 mmHg and he had signs of left heart failure. Cardiac auscultation disclosed a grade 3/6 pansystolic murmur at the apex. Blood cultures were positive for *Streptococcus viridans*.

Transthoracic echocardiography (TTE) showed multiple aortic valve vegetations (some prolapsing into the left ventricular outflow tract), mild aortic regurgitation and a large saccular bulge originating from the anterior mitral valve leaflet and protruding into the left atrium with severe mitral regurgitation (Figure 1); left ventricular systolic function was normal. With transesophageal echocardiography (TEE) it became clear that the saccular bulging on the mitral valve was an anterior mitral valve leaflet aneurysm with two rupture sites (Figure 2). Color flow Doppler showed two regurgitant jets: one through the coaptation margin of the mitral valve leaflets and the other across the perforated aneurysm (Figure 3). There was no evidence of either aortic ring abscess formation or extension along the mitral-aortic intervalvular fibrosa.

Antibiotic therapy was started with vancomycin plus gentamicin (due to penicillin allergy) for infective endocarditis (IE). After clinical stabilization, he was referred for urgent cardiac surgery. Given his clinical stability, surgery was delayed for four more days of antibiotic therapy. The patient died suddenly one day before scheduled surgical intervention.

Discussion

Mitral valve aneurysms (MVAs) are uncommon but potentially serious complications, occurring most frequently in association with aortic valve endocarditis.^{1–4} The first case was reported by Morand in 1729.⁵ In 1970, Gonzalez-Lavin et al.⁶ reported secondary involvement of the mitral

valve with leaflet aneurysm in two (3.4%) patients out of 58 who underwent aortic valve surgery for IE. Similar results were reported in 1992 by Karalis et al.⁷ in a group of 55 patients with aortic valve endocarditis evaluated by TEE. More recent reports present a very low incidence, around 0.2-0.29% of patients who undergo TEE.^{2,4}

Although most frequently associated with IE, other non-infectious etiologies have been reported including congenital cardiac structural defects, extreme forms of mitral valve prolapse, Libman-Sacks endocarditis and connective tissue disorders such as Marfan syndrome, Ehlers-Danlos syndrome, pseudoxanthoma elasticum and osteogenesis imperfecta. ^{4,9-13}

Because MVA is rare in the absence of IE, an infectious etiology will be at least partly responsible for leaflet degeneration. Proposed mechanisms for the development of MVA in the setting of aortic valve endocarditis include direct extension of the infection through the mitral-aortic intervalvular fibrosa to the anterior mitral valve leaflet with abscess formation and subsequent drainage, seeding of the anterior mitral valve leaflet by the aortic regurgitant jet ('jet lesion'), 1,3,8,14-16 or through direct contact with an aortic vegetation prolapsing into the left ventricular outflow tract ('kissing vegetation'), especially if the vegetation exceeds 6 mm in size. 17 These processes are thought to cause localized inflammation, weakness, dissection, and subsequent expansion of the valvular tissue, which in turn protrudes toward the left atrium due to ventricular systolic pressure, leading to aneurysm formation.^{2,18-21} In our case, because aortic regurgitation was only mild, we believe that the most likely mechanism for aneurysm development was previous abscess formation (secondary to direct extension of infection from the aortic valve or a prolapsing aortic vegetation) followed by rupture and drai-

The diagnosis may be suspected by TTE but TEE is more sensitive for detecting MVA, leaflet rupture and mitral regurgitation. Recently, a few reports have highlighted the role of real-time three-dimensional echocardiography to better define the anatomical features of MVA preoperatively. 16,26-28

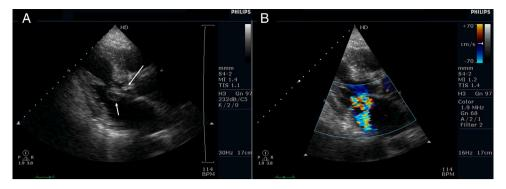

Figure 1 Transthoracic echocardiogram (parasternal long-axis view). (A) Saccular bulge on the atrial side of the anterior mitral valve leaflet (small arrow) and a vegetation on the aortic valve prolapsing into the left ventricular outflow tract, in close contact with the anterior mitral valve leaflet (long arrow); (B) significant mitral regurgitation (color flow Doppler).

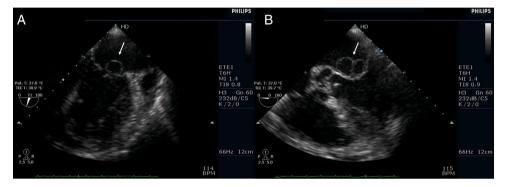

Figure 2 Transesophageal echocardiogram. (A) 2-chamber view: saccular bulge (aneurysm) on the atrial side of the anterior mitral valve leaflet (arrow); (B) 5-chamber view: bilobular image (aneurysm) on the atrial side of the anterior mitral valve leaflet (arrow).

Echocardiography shows MVA as a localized saccular bulge of the mitral valve leaflet toward the left atrium communicating with the left ventricle, expanding in systole and collapsing in diastole.² Diastolic expansion can occur in cases of MVA rupture or severe aortic regurgitation.²⁸ These lesions can vary from a few mm to 4 cm in diameter and may contain thrombi.⁸ The anterior leaflet is much more commonly involved than the posterior leaflet.²⁻⁴ The diagnosis of perforation is based on the presence of a high-velocity regurgitant jet traversing the aneurysm

in systole and further supported by demonstration of an interrupted segment of the aneurysm by two-dimensional examination. 4,29

MVA must be differentiated from various abnormalities with similar echocardiographic appearance including severe mitral valve prolapse, diverticulum of the mitral valve, large valvular vegetation, flail valve leaflet, blood cyst of the papillary muscle, cystic atrial myxoma or non-endothelialized cyst of the mitral valve. ^{24,30} Color flow Doppler helps distinguish an aneurysm from other similar-

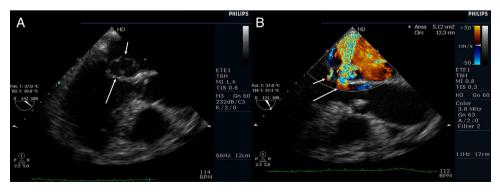

Figure 3 Transesophageal echocardiogram (3-chamber view). (A) Ruptured aneurysm of the anterior mitral valve leaflet. The long arrow points to the entry site and the small arrow points to the exit site of the aneurysm; (B) color Doppler image showing two mitral regurgitation jets: a small jet through the leaflet coaptation point (small arrow) and a much more significant one through the aneurysm (long arrow).

621.e4 M.J. Sousa et al.

looking abnormalities by demonstrating direct communication between the aneurysm and the left ventricle.²²

Potential complications of these aneurysms include rupture, thromboembolism and recurrent infection. MVAs can also cause severe mitral regurgitation due to perforation of the aneurysm or as a result of leaflet coaptation defect caused by the mass effect of the aneurysm, and may precipitate rapid deterioration of hemodynamic status.

The optimal management strategy for MVAs has not yet been well defined. A few reports have shown that conservative management of uncomplicated MVAs, with close follow-up, is possible.^{2,31} In cases of MVA rupture or severe mitral regurgitation or if the patient needs aortic valve replacement surgery, then mitral valve surgery should be considered.^{4,15,31} Conservative mitral valve surgery for aneurysm correction is not always possible; it depends on the degree of valve destruction and the anatomic disorder.³² When it is unsuitable for repair, ^{32–34} mitral valve replacement may be the only viable option.^{25,35,36}

In conclusion, MVAs are rare but potentially life-threatening complications and should be carefully considered in the evaluation of every patient with aortic valve endocarditis. We report a case with impressive images of aortic valve endocarditis complicated by perforated mitral valve aneurysm and severe mitral regurgitation, diagnosed by TEE. This case highlights the importance of early diagnosis with appropriate imaging and timely surgical intervention to prevent fatal outcomes.

Ethical disclosures

Protection of human and animal subjects. The authors declare that no experiments were performed on humans or animals for this study.

Confidentiality of data. The authors declare that they have followed the protocols of their work center on the publication of patient data.

Right to privacy and informed consent. The authors have obtained the written informed consent of the patients or subjects mentioned in the article. The corresponding author is in possession of this document.

Conflicts of interest

The authors have no conflicts of interest to declare.

Acknowledgments

The authors wish to thank the Cardiothoracic Surgery Department of Centro Hospitalar S. João, Porto, for rapidly accepting the patient transfer.

References

 Reid C, Chandraratna A, Harrison E, et al. Mitral valve aneurysm: clinical features, echocardiographic-pathologic correlations. J Am Coll Cardiol. 1983;2:460-4. 2. Vilacosta I, Román J, Sarriá C, et al. Clinical, anatomic, and echocardiographic characteristics of aneurysms of the mitral valve. Am J Cardiol. 1999;84:110–3.

- 3. Raval A, Menkis A, Boughner D. Mitral valve aneurysm associated with aortic valve endocarditis and regurgitation. Heart Surg Forum. 2002;5:298–9.
- Guler A, Karabay C, Gursoy O, et al. Clinical and echocardiographic evaluation of mitral valve aneurysms: a retrospective, single center study. Int J Cardiovasc Imaging. 2014;30: 535–41.
- 5. Jarcho S. Aneurysm of heart valves. Am J Cardiol. 1968;22:273-6.
- Gonzalez-Lavin L, Lise M, Ross D. The importance of the jet lesion in bacterial endocarditis involving the left heart. Surgical considerations. J Thorac Cardiovasc Surg. 1970;59:185–92.
- 7. Karalis D, Bansal R, Hauck A, et al. Transesophageal echocardiographic recognition of subaortic complications in aortic valve endocarditis. Clinical and surgical implications. Circulation. 1992;86:353–62.
- 8. Maclean N, Macdonal M. Aneurysm of the mitral valve in subacute bacterial endocarditis. Br Heart J. 1957;19:550-4.
- Kathir K, Dunn RF. Congenital obstructive mitral valve aneurysm. Int Med J. 2003;33:541–2.
- Ruckel A, Erbel A, Henkel B, et al. Mitral valve aneurysm revealed by cross-sectional echocardiography in a patient with mitral valve prolapse. Int J Cardiol. 1984;6:633–7.
- Takayama T, Teramura M, Sakai H, et al. Perforated mitral valve aneurysm associated with Libman-Sacks endocarditis. Int Med. 2008;47:1605–8.
- **12.** Edynak G, Rawson A. Ruptured aneurysm of the mitral valve in a Marfan-like syndrome. Am J Cardiol. 1963;11:674–7.
- Lebwohl MG, Distefano D, Prioleau PG, et al. Pseudoxanthoma elasticum and mitral-valve prolapse. N Engl J Med. 1982;307:228–31.
- **14.** Cai T, Moody J, Sako E. Mitral valve aneurysm due to severe aortic valve regurgitation. Circulation. 1999;100:e53-6.
- **15.** Gao C, Xiao C, Li B. Mitral valve aneurysm with infective endocarditis. Ann Thorac Surg. 2004;78:2171–3.
- **16.** Citro R, Silverio A, Ascoli R, et al. Anterior mitral valve aneurysm perforation in a patient with pre-existing aortic regurgitation. Monaldi Arch Chest Dis. 2012;78:210–1.
- Piper C, Hetzer R, Korfer R, et al. The importance of secondary mitral valve involvement in primary aortic valve endocarditis. The mitral kissing vegetation. Eur Heart J. 2002;23: 79–86.
- Decroly P, Vandenbossche J, Englert M. Anterior mitral valve aneurysm perforation secondary to aortic valve endocarditis detected by Doppler colour flow mapping. Eur Heart J. 1989;10:186-9.
- 19. Delqado C, Martín R, Vázquez J, et al. The importance of the echocardiographic diagnosis of a mycotic aneurysm of the mitral septal leaflet in infective endocarditis of the aortic valve: the surgical implication. Rev Esp Cardiol. 1991;44:672-6.
- 20. Silbiger JJ. Review: mitral valve aneurysms in infective endocarditis: mechanisms, clinical recognition, and treatment. J Heart Valve Dis. 2009;18:476–80.
- 21. Eisemen M, Schroeder A, Piotr S, et al. An unusual cause of severe mitral regurgitation in a patient with aortic valve endocarditis. J Cardiothorac Vasc Anesth. 2014;28:1432-4.
- 22. Changlani M, Lieb D, Kaczkowski D, et al. The role of color flow Doppler in the echocardiographic diagnosis of mitral valve aneurysm. J Am Soc Echocardiogr. 1993;6:610-2.
- 23. Cziner DG, Rosenzweig BP, Katz ES, et al. Transesophageal versus transthoracic echocardiography for diagnosing mitral valve perforation. Am J Cardiol. 1992;69:1495–7.
- **24.** Mollod M, Felner K, Felner J. Mitral and tricuspid valve aneurysm evaluated by transesophageal echocardiography. Am J Cardiol. 1997;79:1269–72.

- 25. Marcos-Alberca P, Serrano J, Fernández-Rozas I, et al. Aneurysm of the anterior leaflet of the mitral valve secondary to aortic valve endocarditis. J Am Soc Echocardiogr. 2000;13:1050–2.
- **26.** Kharwar R, Mohanty A, Sharma A, et al. Ruptured anterior mitral leaflet aneurysm in aortic valve infective endocarditis evaluation by three-dimensional echocardiography. Echocardiography. 2014;31. E72-6.8.
- 27. Vijay S, Tiwari B, Misra M, et al. Incremental value of threedimensional transthoracic echocardiography in the assessment of ruptured aneurysm of anterior mitral leaflet. Ecocardiography. 2014;31:E24-6.
- **28.** Zegri I, Monivas V, Mingo S, et al. Ruptured aneurysm of the anterior mitral leaflet in aortic valve infective endocarditis. Echocardiography. 2015;32:720–2.
- **29.** Chua A, Chiang C, Lee Y, et al. Perforated aneurysm of the anterior mitral valve a Doppler and two-dimensional echocardiographic report. Chest. 1990;97:753–4.
- Rachko M, Safi A, Yeshou D, et al. Anterior mitral valve aneurysm: a subaortic complication of aortic valve endocarditis: a case report and review of literature. Heart Dis. 2001;3:145-7.

- Gin K, Boone J, Thompson C, et al. Conservative management of mitral valve aneurysm. J Am Soc Echocardiogr. 1993;6: 613–8.
- **32.** Vieira M, Pomerantzeff P, Pillco L, et al. Conservative surgical treatment of mitral valve aneurysm secondary to aortic valve endocarditis. Echocardiography. 2003;20:435–8.
- English T, Honey M, Cleland W. Ruptured true aneurysm of mitral valve. A complication of aortic valve endocarditis. Br Heart J. 1972;34:434-6.
- 34. Ruparelia N, Lawrence D, Elkington A. Bicuspid aortic valve endocarditis complicated by mitral valve aneurysm. J Card Surg. 2011;26:284–6.
- **35.** Gulmez O, Sade L, Yildirir A, et al. Mitral valve aneurysm associated with aortic valve regurgitation. Arch Turk Soc Cardiol. 2009;37:263–5.
- 36. Uematsu S, Ashima K, Tomioka H, et al. Large mitral valve aneurysm with infective endocarditis. BMJ Case Rep. 2015. Published online 15 April 2015. Available at http://casereports.bmj.com/content/2015/bcr-2014-209092.abstract [accessed 31.10.15].