

IMAGE IN CARDIOLOGY

Multiple coronary artery aneurysms

Múltiplos aneurismas nas artérias coronárias

Ana Rita Ferreira*, Henrique Faria, Sílvia Monteiro, Mariano Pêgo

Serviço de Cardiologia A, Centro Hospitalar e Universitário de Coimbra, Hospitais da Universidade de Coimbra, Coimbra, Portugal

Revista Portuguesa de **Cardiologia**

Portuguese Journal of **Cardiology** www.revportcardiol.org

Received 20 July 2015; accepted 21 November 2015 Available online 19 March 2016

A 71-year-old woman was admitted electively to our hospital in October 2013 for vascular surgery of an abdominal aortic aneurysm, diagnosed two months before through abdominal ultrasound performed on an outpatient basis due to recurrent abdominal pain.

Her medical history included hypertension and dyslipidemia. No other cardiovascular disease was known.

During the surgical procedure, the patient developed acute pulmonary edema and was transferred to the intensive care unit. The physical exam was notable for a harsh, grade IV/VI mitral systolic murmur and diffuse lung crackles.

Transthoracic echocardiography performed at the patient's bedside showed moderate depression of left ventricular systolic function (40% ejection fraction) and severe mitral regurgitation. Since abdominal aortic aneurysms are frequently associated with clinically significant coexisting coronary angiography was performed. This showed multiple aneurysms involving all the main coronary arteries without significant stenosis (Figure 1). To better assess the coronary arteries cardiac computed tomography was performed, which showed a large aneurysm involving the anterior descending and circumflex arteries. The right coronary artery also had an aneurysm, smaller than in the left coronary (Figures 2 and 3).

It is still not known how best to handle such aneurysms, and the type of surgical intervention should be

such individualized depending on the patient's clinical charac-

teristics. In this case the option was for medical treatment. During hospitalization, the patient developed atrial fibrillation, so it was decided to maintain antithrombotic therapy after hospital discharge.

2174-2049/© 2016 Sociedade Portuguesa de Cardiologia. Published by Elsevier España, S.L.U. All rights reserved.

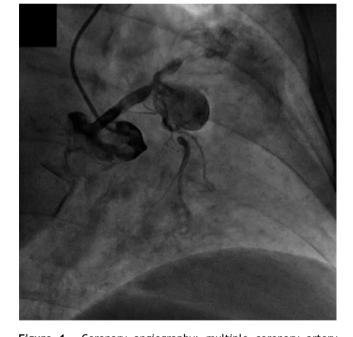





^{*} Corresponding author. *E-mail address*: ritafmup@gmail.com (A.R. Ferreira).

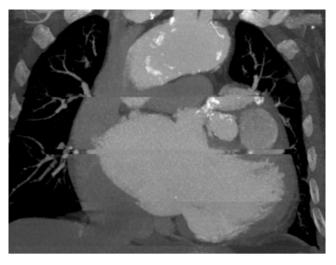

Figure 2 Cardiac computed tomography: a large aneurysm involving the anterior descending and circumflex arteries.

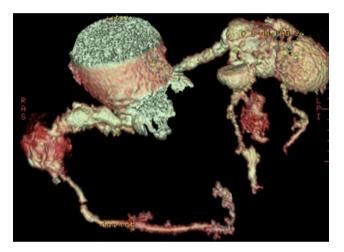

Figure 3 Cardiac computed tomography: coronary artery aneurysms in all epicardial coronary arteries.

Ethical disclosures

Protection of human and animal subjects. The authors declare that no experiments were performed on humans or animals for this study.

Confidentiality of data. The authors declare that they have followed the protocols of their work center on the publication of patient data.

Right to privacy and informed consent. The authors have obtained the written informed consent of the patients or subjects mentioned in the article. The corresponding author is in possession of this document.

Conflicts of interest

The authors have no conflicts of interest to declare.