

# Revista Portuguesa de **Cardiologia**

Portuguese Journal of Cardiology

www.revportcardiol.org



## IMAGE IN CARDIOLOGY

# Juxtaposed right atrial appendage in complex Transposition of the Great Arteries



Justaposição do apêndice auricular direito numa Transposição dos Grandes Vasos

Andreia Francisco<sup>a,\*</sup>, Gerald Greil<sup>b,c</sup>, Owen Miller<sup>c</sup>, Conal Austin<sup>c</sup>, Sujeev Mathur<sup>b,c</sup>

Received 26 June 2014; accepted 16 August 2014 Available online 10 January 2015

We present the case of a twelve-year-old boy with complex transposition of the great arteries (TGA) who was noted to have a juxtaposed right atrial appendage on magnetic resonance imaging (MRI). The patient was delivered prematurely at 33 weeks gestation weighing 2.1 kg. A diagnosis was made of dextrocardia, TGA, inlet muscular ventricular septal defect (VSD) and hypoplastic transverse arch with coarctation. An arterial switch operation with closure of the VSD and extended arch repair was performed at 10 days of age.

The patient has remained well over the last 12 years. Serial outpatient follow-up revealed pulmonary regurgitation. An MRI scan was performed to quantify the regurgitation, ventricular volumes and function, which

showed dextrocardia with normal connections but an unusual ventricular orientation with the right ventricle (RV) to the right and posterior to the left ventricle (LV). The RV was moderately dilated (Figure 1A and B). There was moderate pulmonary regurgitation but no outflow obstruction or branch pulmonary stenosis. The aortic root was mildly dilated. The MRI images clearly delineated juxtaposition of the right atrial appendage (RAA) (left juxtaposition). The RAA is seen coursing posterior to the great arteries towards the left side, over the left atrium (LA), and superior to the left atrial appendage. Both the atrial appendages are seen positioned to the left of the great vessels (Figure 2A and B).

Juxtaposition of atrial appendages is a rare congenital cardiac malformation (incidence 1%). Left juxtaposition is six times more frequent than right. The most common anomalies associated with juxtaposition include TGA, tricuspid atresia, cardiac malposition and subaortic infundibulum.

E-mail address: andreia.francisco@gmail.com (A. Francisco).

<sup>&</sup>lt;sup>a</sup> Pediatric Cardiology Department, Centro Hospitalar e Universitário de Coimbra, Coimbra, Portugal

<sup>&</sup>lt;sup>b</sup> Cardiovascular MRI Department, Kings College, London, UK

<sup>&</sup>lt;sup>c</sup> Department of Congenital Heart Disease, Evelina London Children's Hospital, Guy's & St. Thomas NHS Foundation Trust, London, UK

<sup>\*</sup> Corresponding author.

80 A. Francisco et al.

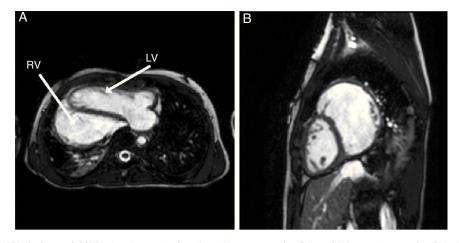

Figure 1 Cardiac MRI (balanced SSFP cine images) showing (A) apex to the RV and LV anterior to the RV; (B) LV anterior to the dilated RV.

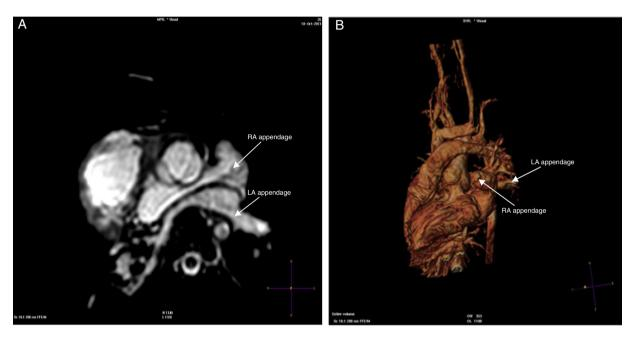

**Figure 2** (A) Cardiac MRI (balanced SSFP cine images), axial view, showing juxtaposed RAA on the left side: RAA has triangular shape and LAA has tubular shape. (B) 3D-balanced SSFP volume rendered view showing left juxtaposition.

#### Ethical disclosures

**Protection of human and animal subjects.** The authors declare that no experiments were performed on humans or animals for this study.

**Confidentiality of data.** The authors declare that they have followed the protocols of their work center on the publication of patient data.

**Right to privacy and informed consent.** The authors declare that no patient data appear in this article.

## Conflicts of interest

The authors have no conflicts of interest to declare.