

Revista Portuguesa de **Cardiologia**Portuguese Journal of **Cardiology**

www.revportcardiol.org



CASE REPORT

Congenital coronary artery fistula in an intercoronary communication between the left main and the diagonal branch of the left anterior descending coronary artery: An interesting case report



Yasin Turker*, Hakan Tibilli

Department of Cardiology, Duzce University, Duzce, Turkey

Received 17 June 2013; accepted 4 July 2013

KEYWORDS

Acute coronary syndrome; Coronary artery fistula; Intercoronary communication

Abstract Intercoronary communication is a very rare coronary artery anomaly. It is defined as an open-ended circulation with bidirectional blood flow between two coronary arteries. Coronary artery fistulas are abnormal communications between a coronary artery and a cardiac chamber or major vessel. A 62-year-old man was admitted to our hospital with sudden development of general weakness, dizziness and a sensation of compression in his chest. At presentation his blood pressure was 80/40 mmHg and heart rate was 65 beats/min. The ECG revealed sinus rhythm and 1-2 mm ST elevation in the anterior leads. The patient was taken to the catheterization laboratory for percutaneous coronary intervention. The left main and left circumflex coronary arteries were normal. Coronary angiography showed a communication between the left main and the diagonal branch of the left anterior descending and a fistula between the intercoronary connection and the left atrium. The other coronary arteries were normal. Laboratory test results, including cardiac troponin I and creatine kinase-MB levels, were normal. The angina symptoms disappeared and the ST elevation resolved within four hours. We report an interesting case of congenital coronary artery fistula in an intercoronary communication between the left main and the diagonal branch of the left anterior descending coronary artery presenting as an acute coronary syndrome. To the best of our knowledge, this is the first case in the literature involving a coronary artery fistula in an intercoronary communication. © 2013 Sociedade Portuguesa de Cardiologia. Published by Elsevier España, S.L. All rights reserved.

E-mail address: dryasinturker@hotmail.com (Y. Turker).

^{*} Corresponding author.

55.e2 Y. Turker, H. Tibilli

PALAVRAS-CHAVE

Síndrome coronária aguda; Fístula da artéria coronária; Comunicação intercoronária Fístula congénita da artéria coronária na comunicação intercoronária entre o trono comum e um ramo diagonal da artéria coronária descendente anterior esquerda: um caso clínico interessante

Resumo A comunicação intercoronária é uma anomalia muito rara da artéria coronária. Define-se como circulação em aberto com um fluxo sanguíneo bidirecional entre as duas artérias coronárias. As fístulas das artérias coronárias são comunicações anormais entre a artéria coronária e uma câmara cardíaca ou um vaso principal. Um homem de 62 anos foi admitido no nosso hospital revelando fraqueza geral súbita, tonturas e sensação de compressão no peito. No momento apresentava pressão arterial de 80 mmHg/40 mmHg e frequência cardíaca de 65 batimentos/min. O eletrocardiograma (ECG) revelou ritmo sinusal e elevação do segmento ST de 1-2 mm nas derivações anteriores. O doente foi conduzido para o laboratório de hemodinâmica para intervenção coronária percutânea. O tronco comum e as artérias coronárias circunflexas esquerdas estavam normais. A angiografia coronária mostrou uma comunicação entre o tronco comum e o ramo diagonal da artéria descendente anterior e uma fístula entre a comunicação intercoronária e a aurícula esquerda. As outras artérias coronárias estavam normais. Os resultados dos testes laboratóriais, incluindo os níveis de troponina I cardíaca e de creatina-kinase MB estavam normais. Os sintomas de angina desapareceram e a elevação do segmento ST foi resolvida após 4 horas. Relatamos um caso interessante de uma fístula congénita da artéria coronária na comunicação intercoronária entre o tronco comum e o ramo diagonal da artéria coronária descendente anterior esquerda apresentadas como uma síndrome coronária aguda. De acordo com o nosso conhecimento relatamos o primeiro caso na literatura que envolve uma fístula da artéria coronária na comunicação intercoronária.

© 2013 Sociedade Portuguesa de Cardiologia. Publicado por Elsevier España, S.L. Todos os direitos reservados.

Introduction

Intercoronary communication is a very rare coronary artery anomaly, with a prevalence of 2.37/100 000. It is defined as an open-ended circulation with bidirectional blood flow between two coronary arteries. It can be distinguished from collateral arteries by its angiographic features, and in itself does not usually reflect underlying coronary artery disease. Intercoronary arterial connections are thought to be congenital in origin. Compared with collaterals, intercoronary arterial connections are larger in diameter (>1 mm), extramural, and straight. Furthermore, the structure of an intercoronary arterial connection is typical of an epicardial coronary artery, with a well-defined muscular layer. In the structure of an intercoronary artery, with a well-defined muscular layer.

Coronary artery fistulas are abnormal communications between a coronary artery and a cardiac chamber or major vessel.⁴ They may be congenital or acquired due to trauma or iatrogenic causes. Angiographic series reveal an incidence of coronary artery fistula in adults of 0.3–0.8%.^{4–6} Most of these patients are asymptomatic, but heart failure, angina, myocardial infarction, coronary steal, endocarditis, and dyspnea have been reported.⁷

We report an interesting case of congenital coronary artery fistula in an intercoronary communication between the left main and the diagonal branch of the left anterior descending coronary artery presenting as an acute coronary syndrome.

To the best of our knowledge, this is the first case in the literature involving a coronary artery fistula in an intercoronary communication.

Case report

A 62-year-old man was admitted to our hospital with sudden development of general weakness, dizziness and a sensation of compression in his chest. He had a history of diabetes mellitus. At presentation his blood pressure was 80/40 mmHg and heart rate was 65 beats/min. The ECG revealed sinus rhythm and 1-2 mm ST elevation in the anterior leads (Figure 1). The patient was taken to the catheterization laboratory for percutaneous coronary intervention. The left main and left circumflex coronary arteries were normal. Coronary angiography showed a communication between the left main and the diagonal branch of the left anterior descending and a fistula between the intercoronary connection and the left atrium (Figure 2). The other coronary arteries were normal. Laboratory test results, including cardiac troponin I and creatine kinase-MB levels, were normal. The angina symptoms disappeared and the ST elevation resolved within four hours (Figure 3). To the best of our knowledge, this is the first case in the literature involving a congenital coronary artery fistula in an intercoronary communication.

Discussion

The hemodynamic consequences of coronary artery fistulas are variable depending on shunt size, site of the shunt and presence of other underlying heart disease.⁸ Fifty percent of patients with large or multiple fistulas may develop complications, which may include bacterial

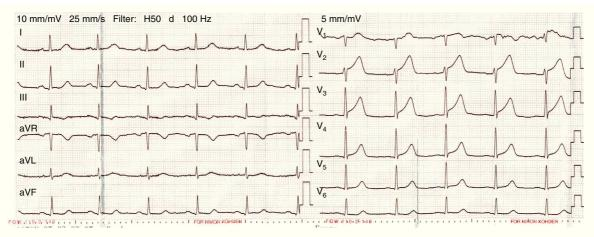

Figure 1 Electrocardiogram revealing 1-2 mm ST elevation in the anterior leads.

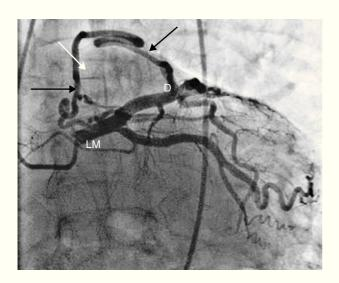

Figure 2 Contrast injection in the left coronary artery showing a large connection between the left main and the diagonal branch of the left anterior descending (black arrow) and a fistula between the intercoronary connection and the left atrium (white arrow). D: diagonal; LM: left main.

endocarditis, thrombosis, aneurysm formation, dissection, rupture, premature atherosclerosis, pulmonary hypertension, myocardial ischemia, or infarction.⁹

The functional significance of large intercoronary communications between normal coronary arteries is unclear but one may speculate that they have a potential role in protecting the myocardium should significant atherosclerosis develop in either of the patent arteries³; on the other hand, myocardial ischemia could result if an unidirectional intercoronary communication causes a coronary steal phenomenon that results in inadequate perfusion. ¹⁰ The ischemic consequences of an intercoronary connection with unidirectional flow may be explained by its similarity to a fistula from a coronary artery to a low-pressure cardiac space. ¹¹

We believe that an intercoronary communication between the left main and the diagonal branch of the left anterior descending coronary artery and a congenital coronary artery fistula may be the cause of ischemia in this case.

Ethical disclosures

Protection of human and animal subjects. The authors declare that the procedures followed were in accordance with the regulations of the relevant clinical research ethics

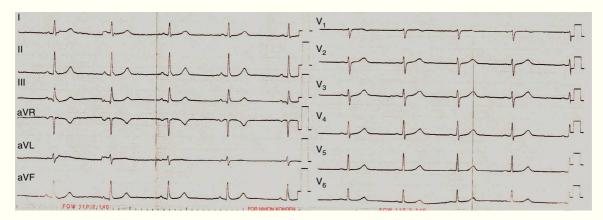

Figure 3 Electrocardiogram demonstrating normal sinus rhythm.

55.e4 Y. Turker, H. Tibilli

committee and with those of the Code of Ethics of the World Medical Association (Declaration of Helsinki).

Confidentiality of data. The authors declare that they have followed the protocols of their work center on the publication of patient data and that all the patients included in the study received sufficient information and gave their written informed consent to participate in the study.

Right to privacy and informed consent. The authors have obtained the written informed consent of the patients or subjects mentioned in the article. The corresponding author is in possession of this document.

Conflicts of interest

The authors have no conflicts of interest to declare.

References

- 1. Yamanaka O, Hobbs RE. Coronary artery anomalies in 126,595 patients undergoing coronary arteriography. Cathet Cardiovasc Diagn. 1990;21:28–40.
- Reig J, Jornet A, Petit M. Direct connection between the coronary arteries in the human heart. Intercoronary arterial continuity. Angiology. 1995;46:235–42.

- 3. Voci G, Patel RB, Trivedi AD, et al. Angiographic demonstration of congenital intercoronary communication in normal adults. Am J Cardiol. 1987;59:1205–6.
- Vavuranakis M, Bush CA, Boudoulas H. Coronary artery fistulas in adults: incidence, angiographic characteristics, natural history. Cathet Cardiovasc Diagn. 1995;35:116–20.
- 5. Cieslinski G, Rapprich B, Kober G. Coronary anomalies: incidence and importance. Clin Cardiol. 1993;16:711–5.
- **6.** Angelini P. Normal and anomalous coronary arteries: definitions and classification. Am Heart J. 1989;117:418–34.
- Vijayvergiya R, Bhadauria PS, Jeevan H, et al. Myocardial ischemia secondary to dual coronary artery fistulas draining into main pulmonary artery. Int J Cardiol. 2010;140: e30-3.
- 8. Luo L, Kebede S, Wu S, et al. Coronary artery fistulae. Am J Med Sci. 2006;332:79–84.
- Gowda RM, Vasavada BC, Khan IA. Coronary artery fistulas: clinical and therapeutic considerations. Int J Cardiol. 2006:107:7-10.
- Gur M, Yilmaz R, Demirbag R. Unidirectional communication between the circumflex and right coronary arteries: a very rare coronary anomaly and cause of ischemia. Int J Cardiovasc Imaging. 2006;22:339–42.
- 11. Androulakis A, Chrysohoou C, Barbetseas J, et al. Arteriovenous connection between the aorta and the coronary sinus through a giant fistulous right coronary artery. Hellenic J Cardiol. 2008;49:48–51.