





## IMAGE IN CARDIOLOGY

# Late myocardial perforation by pacemaker lead in an asymptomatic patient $\stackrel{\scriptscriptstyle \, \ensuremath{\scriptscriptstyle \propto}}{}$

# Perfuração tardia do miocárdio por cateter de *pacemaker* em doente assintomática

## Maria Helena Valentim<sup>a,\*</sup>, Ana Cristina Ferreira<sup>b</sup>, Carla Saraiva<sup>a</sup>

<sup>a</sup> Serviço de Radiologia, Hospital de São Francisco Xavier, Centro Hospitalar de Lisboa Ocidental, Lisboa, Portugal <sup>b</sup> Serviço de Cardiologia, Hospital de São Francisco Xavier, Centro Hospitalar de Lisboa Ocidental, Lisboa, Portugal

Received 27 September 2012; accepted 22 October 2012 Available online 10 July 2013

A 74-year-old woman had undergone implantation of a permanent pacemaker (VDD) for grade 3 atrioventricular block two years previously, with no intervening complications. At a routine follow-up consultation, although she presented no symptoms, pacemaker dysfunction was detected (undersensing and failure to capture). A posteroanterior chest X-ray showed the pacemaker lead tip protruding outside the heart (Figure 1). Thoracic 16-slice multidetector computed tomography, with multiplanar and three-dimensional reconstructions, confirmed the position of the lead tip outside the heart, with an intrathoracic course towards the diaphragm (Figures 2–4).

Perforation of the myocardium by a pacemaker lead is a major, albeit uncommon, complication of such devices, with an incidence of 0.3-1.2%.

Perforations are classified as acute (5–7 days after device implantation), subacute (7–30 days) or late (more than 30 days). Most cases reported in the literature occurred in the first year.

Most patients with myocardial perforation are symptomatic, with chest pain, dyspnea, hypotension or

☆ Please cite this article as: Valentim MH, et al. Perfuração tardia do miocárdio por cateter de pacemaker em doente assintomática. Rev Port Cardiol. 2013. http://dx.doi.org/10.1016/j.repc.2012.10.009

\* Corresponding author.

*E-mail address*: mariahelenavalentim@gmail.com (M.H. Valentim).

pacemaker dysfunction. Occasionally there may be symptoms triggered by stimulation of the chest wall muscles or hiccups through stimulation of the diaphragm. More rarely, as in the present case, the patient can be completely asymptomatic, and a high level of suspicion is required. Conventional X-ray and computed tomography can confirm the diagnosis and determine the lead course.

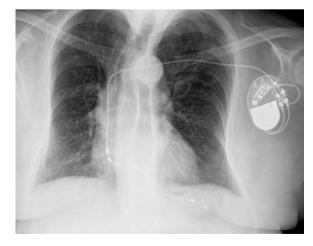

**Figure 1** Posteroanterior chest X-ray, showing the pacemaker lead tip outside the heart, below the contour of the left hemidiaphragm.

2174-2049/\$ - see front matter © 2012 Sociedade Portuguesa de Cardiologia. Published by Elsevier España, S.L. All rights reserved.

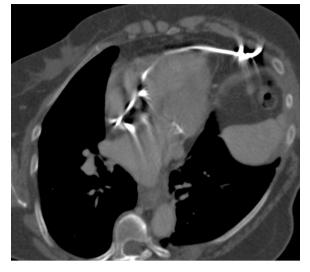

**Figure 2** Multidetector computed tomography, with multiplanar reconstruction in oblique axial view, showing the lead course, initially intraventricular and then passing through the right ventricular free wall, with its tip in the paracardiac fat on the left side, close to the chest wall. No pericardial effusion or significant changes in mediastinal fat were observed.

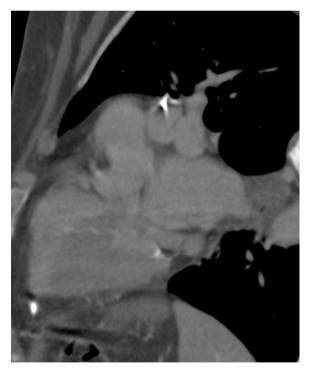

**Figure 3** Multidetector computed tomography with multiplanar reconstruction in sagittal oblique view, showing the position of the lead tip outside the heart in the anterior mediastinum, above the diaphragm.

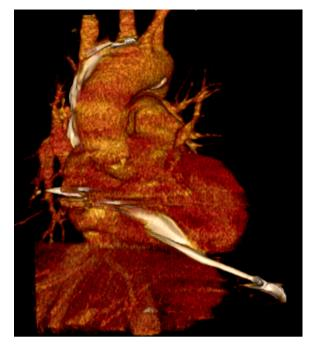

**Figure 4** Multidetector computed tomography, threedimensional reconstruction, clearly showing the lead tip outside the heart.

#### Ethical disclosures

The authors declare that no experiments were performed on humans or animals for this study.

**Confidentiality of data.** The authors declare that no patient data appear in this article.

**Right to privacy and informed consent.** The authors declare that no patient data appear in this article.

#### **Conflicts of interest**

The authors have no conflicts of interest to declare.