

Revista Portuguesa de Cardiologia Portuguese Journal of Cardiology www.revportcardiol.org



CASE REPORT

## 

Hélder Dores<sup>a,\*</sup>, Rui Campante Teles<sup>a</sup>, António Nogueira<sup>b</sup>, Manuel Almeida<sup>a</sup>, Humberto Messias<sup>b</sup>, José Diogo Barata<sup>c</sup>, Miguel Mendes<sup>a</sup>

<sup>a</sup> Serviço de Cardiologia, Hospital de Santa Cruz – Centro Hospitalar de Lisboa Ocidental, Lisboa, Portugal

<sup>b</sup> Serviço de Cirurgia Geral, Hospital de Santa Cruz – Centro Hospitalar de Lisboa Ocidental, Lisboa, Portugal

<sup>c</sup> Serviço de Nefrologia, Hospital de Santa Cruz – Centro Hospitalar de Lisboa Ocidental, Lisboa, Portugal

Received 20 June 2011; accepted 24 April 2012 Available online 26 November 2012

#### **KEYWORDS**

Renal transplantation; Renal artery stenosis; Thrombus aspiration **Abstract** We describe the case of a patient with chronic renal failure under hemodialysis for five years who, after renal transplantation, developed acute renal failure and hypertension refractory to medical therapy. Given the clinical and imaging (renal ultrasound and computed tomography) suspicion of renal artery graft thrombosis, invasive angiography was performed, which confirmed the diagnosis. The therapeutic approach consisted of percutaneous thrombus aspiration and subsequent balloon angioplasty of the entire artery, followed by stent implantation in a second procedure. The clinical course was uneventful with improvement of renal function and normalization of blood pressure.

The case highlights the importance of percutaneous intervention in the management of patients with vascular complications after transplantation, with successful application of a procedure normally used in the setting of acute myocardial infarction – percutaneous thrombus aspiration and implantation of a drug-eluting vascular stent.

 $\ensuremath{\mathbb{C}}$  2011 Sociedade Portuguesa de Cardiologia. Published by Elsevier España, S.L. All rights reserved.

#### PALAVRAS-CHAVE

Transplante renal; Estenose da artéria renal; Aspiração de trombos

# Aspiração de trombos por via percutânea em estenose da artéria renal após transplante renal

**Resumo** Descreve-se um caso de um doente com doença renal crónica sob hemodiálise durante cinco anos, que após transplantação renal desenvolveu um quadro de insuficiência renal aguda e hipertensão arterial refractária à terapêutica médica. Pela suspeita clínica e imagiológica (ecografia e tomografia computadorizada renal) de trombose da artéria renal do enxerto, realizou-se angiografia invasiva que confirmou o diagnóstico. A abordagem terapêutica efectuada consistiu em aspiração por via percutânea de material trombótico e subsequente angioplastia por balão em toda a extensão da artéria e em segundo tempo com implantação de

\* Please cite this article as: Dores, H. Aspiração de trombos por via percutânea em estenose da artéria renal após transplante renal. Rev Port Cardiol. 2012. http://dx.doi.org/10.1016/j.repc.2012.04.017.

\* Corresponding author.

*E-mail address*: heldores@hotmail.com (H. Dores).

2174-2049/\$ - see front matter © 2011 Sociedade Portuguesa de Cardiologia. Published by Elsevier España, S.L. All rights reserved.

um stent. A evolução decorreu sem complicações, com melhoria da função renal e normalização do perfil tensional.

Este caso reforça a importância da intervenção percutânea na abordagem dos doentes com complicações vasculares após transplante, pela aplicação com sucesso de uma técnica habitualmente utilizada no contexto de enfarte agudo do miocárdio – aspiração de trombos por via percutânea e implantação de *stent* farmacológico vascular.

© 2011 Sociedade Portuguesa de Cardiologia. Publicado por Elsevier España, S.L. Todos os direitos reservados.

#### Introduction

There have been constant advances in percutaneous endovascular techniques in recent years. Their proven efficacy in various areas, with low rates of complications, has led to a widening of their indications.

Balloon angioplasty, with or without stenting, is frequently used to treat peripheral arterial thrombosis. This approach has an important role in the renal artery bed, particularly in cases of renal artery stenosis after renal transplantation, due to its efficacy and potential clinical impact.

A recently developed technique used in primary angioplasty to treat acute myocardial infarction is thrombectomy by percutaneous manual aspiration of intracoronary thrombi. We describe the case of a patient with renal artery thrombosis after renal transplantation who underwent successful percutaneous thrombus aspiration. Quite apart from its clinical interest, no previous cases have been reported of this technique being performed in the context of renal artery thrombosis after renal transplantation.

#### Case report

We present the case of a 64-year-old man with a history of chronic renal disease due to IgA nephropathy, under hemodialysis for five years. He received a right kidney transplant from a cadaver donor in November 2010.

In the immediate post-transplant period, the patient developed oliguria and anuria, necessitating renal function replacement therapy by hemodialysis. Renal ultrasound identified a ureteral obstruction with hydronephrosis. Following implantation of a ureteral stent, diuresis was restored and the pyelocaliceal dilatation was reverted. Renography, which had initially revealed severe hypoperfusion and hypofunction of the transplanted kidney compatible with acute tubular necrosis, showed improved graft perfusion and function after the procedure.

He was discharged a month after transplantation, clinically stable, with serum creatinine 2.9 mg/dl.

On emergency re-evaluation a week after discharge, the patient presented signs of heart failure, with severe lower limb edema, orthopnea and persistently high blood pressure (BP) (mean BP > 180/90 mmHg). Despite diuretic and BP-lowering therapy, his symptoms did not improve, with worsening renal function (peak serum creatinine

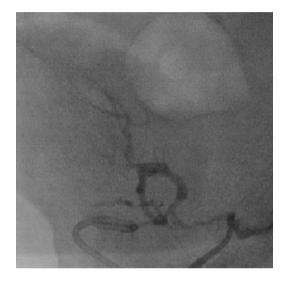

**Figure 1** Digital subtraction angiography showing hypoperfusion of the renal graft, with heterogeneous diffuse images in the renal artery suggestive of organized thrombi.

8.64 mg/dl). Rapid urine testing revealed leukocyturia and microscopic hematuria. Renography showed good perfusion but graft dysfunction. Due to suspicion of transplant rejection, a renal biopsy was performed, which showed incipient acute tubular necrosis. Renal ultrasound revealed allograft renal artery stenosis; computed tomography (CT) enabled better characterization, showing slow uptake of contrast and an endoluminal image interpreted as a thrombus, partially occluding the renal artery.

It was therefore decided to perform invasive angiography via right femoral artery access, which showed reduced flow in the renal artery graft and multiple diffuse hyperdense images suggestive of organized thrombi along the entire course of the renal artery of the transplanted kidney (Figure 1). This was followed by selective cannulation of the renal artery using an internal mammary catheter and introduction of a  $0.14^{\prime\prime}$  Balance Middleweight Universal II Guide Wire (Abbott Vascular<sup>®</sup>); the intra-arterial material was aspirated using a Pronto V3 (Vascular Solutions, Inc.<sup>®</sup>) 6F extraction catheter. Macroscopically the aspirated material was of thrombotic appearance (Figures 2–4). Balloon angioplasty was then performed of the entire renal artery (Figure 5). There was immediate angiographic improvement, and the renal shadow could be visualized, but with slight

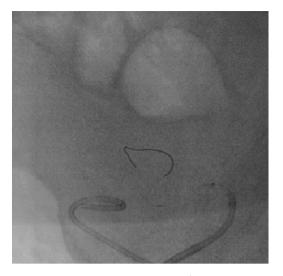

**Figure 2** Introduction of the PRONTO<sup>®</sup> extraction catheter for manual aspiration of intra-arterial material.

wall irregularities (Figure 6). Adjuvant pharmacological therapy consisted of aspirin (100 mg/day) and unfractionated heparin (5000-U bolus followed by 100 U/kg/h) for 72 hours, and then oral anticoagulation with warfarin (INR target 2.0–3.0).

The patient rapidly stabilized in clinical and hemodynamic terms, and renal function improved (serum creatinine 2–3 mg/dl). Echographic assessment showed the transplanted kidney with regular contours and good corticomedullary differentiation and no dilatation of the pyelocaliceal system.

At 30-day follow-up, worsening of renal function was again observed (serum creatinine 4.09 mg/dl); CT angiography was repeated, followed by renal angiography, which showed restenosis. Angioplasty of the allograft renal artery was repeated using the same technique as before, but with implantation of a  $3.0 \text{ mm} \times 28$ -mm everolimuseluting Promus Element stent (Boston Scientific®) at 16 atm (Figures 7 and 8). The patient's clinical course was favorable after this intervention and there had been no recurrence or other relevant clinical events at three-month follow-up.

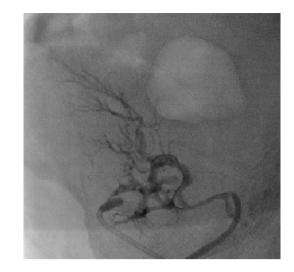

**Figure 4** Perfusion in the renal artery graft after thrombus aspiration.

#### Discussion

Allograft renal artery stenosis is a relatively frequent complication after renal transplantation, with an incidence of up to 23%.<sup>1</sup> However, there are widely differing definitions of stenosis, due to differences in diagnostic techniques; not all patients undergo renal angiography.<sup>2</sup>

The main clinical manifestations of renal artery stenosis after renal transplantation are hypertension refractory to medical therapy and graft dysfunction leading to worsening renal function.<sup>2-4</sup> Around 1–5% of cases of hypertension and at least 75% of vascular complications after transplantation are attributable to renal artery stenosis.<sup>5,6</sup> However, there is a wide clinical spectrum, ranging from asymptomatic disease with hypertension as the only manifestation to acute heart failure.<sup>4</sup> Doppler ultrasound screening of renal artery grafts in asymptomatic patients detected renal stenosis in 12.4% of cases.<sup>4,7</sup>

The presence of an audible murmur in the iliac-femoral region is a common sign but is nonspecific and does not correlate with lesion severity, since there can be

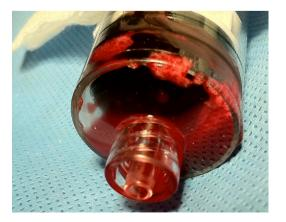

**Figure 3** Macroscopic evidence of thrombotic material in the aspiration syringe.

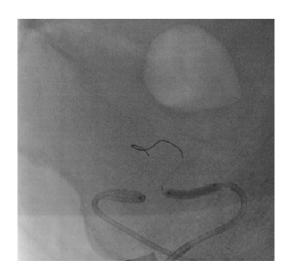

Figure 5 Balloon angioplasty of the transplant renal artery.

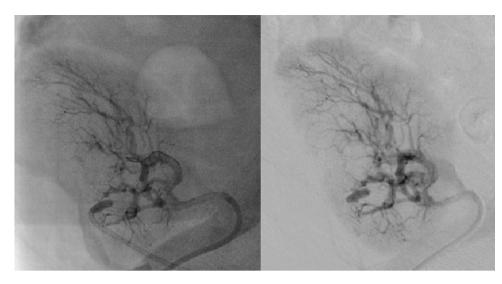

Figure 6 Perfusion in the renal artery graft after balloon angioplasty.

critical stenosis with no murmur. The finding may merely reflect physiological turbulence of blood flow close to the anastomosis.<sup>1</sup>

The main causes of renal artery stenosis after renal transplantation are iatrogenic, mostly related to the surgical technique used at the anastomosis site. Other triggering factors are vessel lesions during preservation or clamping, and torsion or angulation of the artery. Most stenoses are located immediately proximal or distal to the anastomosis, but they can also be diffuse or multiple.<sup>1-4</sup> The presence of atherosclerosis in the donor or recipient is an important predisposing factor, mainly associated with late stenosis.<sup>8</sup> In the case presented, the angiographic presentation of obliteration of the entire renal artery suggested diffuse atherosclerotic disease of the allograft. Other mechanisms such as immunological causes or local thrombosis due to inadequate flow in the graft are less likely, given the patient's immunosuppressive therapy and good urinary output in the first postoperative month.

Several different imaging techniques have been used in the diagnosis of renal artery stenosis, including Doppler ultrasound, magnetic resonance and CT. Of these, Doppler ultrasound is an invaluable tool due to the wide experience with this technique in post-transplant evaluation, together with good reproducibility and accessibility and the fact that it can be performed at the patient's bedside, essential in intensive care units.<sup>2</sup>

Nevertheless, invasive arteriography remains the gold standard diagnostic method. On rare occasions it can lead to complications, such as contrast nephropathy with worsening of renal function, distal thromboembolism with irreversible graft loss, arterial dissection and vascular access complications including hematomas, pseudoaneurysms and arteriovenous fístulas.<sup>6,9</sup> It is thus not considered a routine screening procedure for transplant renal artery stenosis, but is indicated when there is a high degree of clinical suspicion (refractory hypertension and worsening renal function) on the basis of noninvasive exams.<sup>2,4</sup>

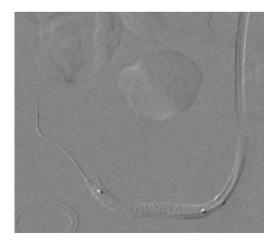

Figure 7 Implantation of stent in the renal artery graft.

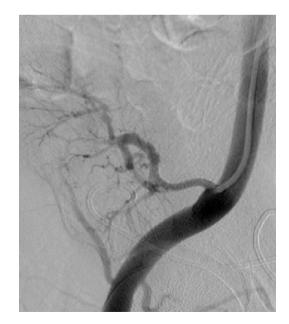

Figure 8 Angiogram of the graft after stent angioplasty.

Although renal artery graft stenosis can be diagnosed early, in most cases the diagnosis is established later, between 3 and 24 months after transplantation.<sup>10</sup>

The therapeutic approach to transplant renal artery thrombosis can be: (1) conservative, with medical therapy to control BP (short-acting low-dose angiotensin-converting enzyme inhibitors) after excluding decline in renal function or hemodynamic repercussions; (2) percutaneous intervention; or (3) surgical.<sup>9,11</sup> A few cases of spontaneous regression of arterial stenosis have been reported.

Percutaneous intervention with balloon angioplasty is the first-line treatment in most patients. The technique has been thoroughly validated for treating coronary stenosis, and its application in other contexts including transplant renal artery stenosis is associated with high success rates; immediate success is over 90%,  $^{12-14}$  and arterial patency after five years is over 85%.  $^{15}$  It has greater efficacy in short linear lesions distal to the anastomosis.  $^{9}$  However, the rate of recurrence can reach 30% at 6–8 months if performed without stent implantation, as opposed to less than 10% in combined balloon and stent angioplasty.  $^{12,16}$ 

The use of drug-eluting stents in this context has not been described. In the case reported, the initial approach deliberately did not include implantation of a stent due to the increased amount of contrast this would require in a case of obstructive renal failure and the fact that it could result in reduced flow. This innovative solution was subsequently adopted as it was considered the most appropriate given the favorable clinical course following the initial procedure and restenosis after balloon angioplasty despite immunosuppression with oral sirolimus. The choice of stent diameter was guided angiographically since there was insufficient guidewire length to perform intravascular ultrasound.

Surgery is an option in cases of unsuccessful angioplasty or of severe lesions that cannot be accessed percutaneously.<sup>3</sup> Success rates range between 63% and 92%, with a recurrence rate of 12%, but complications are more frequent and severe than for percutaneous intervention.<sup>10,17</sup>

There are no defined clinical parameters to monitor renal perfusion, including for BP and serum creatinine levels. Nevertheless, there is early improvement in these parameters after percutaneous treatment of renal stenoses.<sup>14</sup> Interventions are assessed and monitored by Doppler ultrasound.

In the case presented, a setting suggestive of renal artery graft stenosis began around 40 days after renal transplantation, with a typical presentation of hypertension refractory to medical therapy and acute renal failure. Noninvasive imaging techniques supported this diagnosis, confirmed by invasive angiography, which enabled characterization of the extent and severity of the lesions (multiple and diffuse stenoses along the entire course of the transplant renal artery) as well as the type of lesion (digital subtraction images suggestive of intra-arterial thrombotic material). The initial treatment option was mechanical thrombectomy, as used in acute myocardial infarction, which was uneventful and confirmed the presence of thrombi, followed by balloon angioplasty of the entire renal artery.

Intra-arterial thrombi can result in distal embolization and the no-reflow phenomenon, which is responsible for microvascular obstruction and reduced myocardial perfusion in acute myocardial infarction. Various techniques have been developed to prevent such embolization and protect the microcirculation in this context, including percutaneous thrombus aspiration.<sup>18</sup> This technique has been prospectively assessed in ST-segment elevation myocardial infarction, and is associated with reduction in clinical and angiographic events.<sup>19</sup> Given the pathophysiological mechanisms underlying intra-arterial thrombi, it can be assumed that its impact will be similar in other arterial beds, and it is thus a promising technique in these cases.

Despite recent advances in percutaneous intervention for renal artery stenosis in transplant recipients, some questions remain: how to determine whether a stenosis is significant; what is the long-term outcome after revascularization; and how and when to monitor interventions during follow-up.

### **Conflicts of interest**

The authors have no conflicts of interest to declare.

#### References

- 1. Fervenza FC, Lafayette RA, Alfrey EJ, et al. Renal artery stenosis in kidney transplants. Am J Kidney Dis. 1996;61:215–9.
- Buturovic-Ponikvar J. Renal transplant artery stenosis. Nephrol Dial Transplant. 2003;18:74–7.
- Plak W, Jezior D, Garcarek, et al. Incidence and outcomes of transplant renal artery stenosis: single center experience. Transplant Proc. 2006;38:131-2.
- 4. Bruno S, Remuzzi G, Ruggenenti P. Transplant renal artery stenosis. J Am Soc Nephrol. 2004;15:134.
- Luke RG, Curtis J. Biology and treatment of transplant hypertension. In: Laragh JH, Brenner BM, editors. Hypertension: pathophysiology, diagnosis and management. New York: Raven Press; 1995. p. 2471–83.
- Fernandez LG, Zudaire JJ, Isa WA, et al. Vascular complications in 237 recipients of renal transplant from cadaver. Acta Urol Esp. 1992;16:292–5.
- Wong W, Fynn SP, Higgins RM, et al. Transplant renal artery stenosis in 77 patients: does it have an immunological cause? Transplantation. 1996;61:215–9.
- Becker BN, Odorico JS, Becker YT, et al. Peripheral vascular disease and renal transplant artery stenosis: a reappraisal of transplant renovascular disease. Clin Transplant. 1999;13:349–55.
- Benoit G, Hiesse C, Icard P, et al. Treatment of renal artery stenosis after renal transplantation. Transplant Proc. 1987;19:3600-1.
- 10. Roberts JP, Ascher NL, Fryd DS, et al. Transplant renal artery stenosis. Transplantation. 1989;48:580-3.
- 11. O'Neill WC, Baumgarten DA. Ultrasonography in renal transplantation. Am J Kidney. 2002;39:663–78.
- Raynoud A, Bedrossian J, Remy P, et al. Percutaneous transluminal angioplasty of renal transplant renal arterial stenosis. Am J Roentgenol. 1986;146:853–7.
- Henning BF, Kuchlbauer S, Boger CA, et al. Percutaneous transluminal angioplasty as first-line treatment of transplant renal artery stenosis. Clin Nephrol. 2009;71:543–9.
- Beecroft JR, Rajan DK, Clark TW, et al. Transplant renal artery stenosis: outcome after percutaneous intervention. J Vasc Interv Radiol. 2004;15:1407–13.
- Raynaud A, Lucino S, Almeida MC, et al. Percutaneous endoluminal angioplasty of transplanted kidney. Long-term follow-up. J Radiol. 1994;75:81–6.

- Leertouwer TC, Gussenhoven EJ, Bosch JL, et al. Stent placement for renal arterial stenosis: where do we stand? A meta-analysis. Radiology. 2000;216: 78–85.
- 17. Imanishi M, Akabane S, Takamiya M, et al. Critical degree of renal arterial stenosis that causes hypertension in dogs. Angiology. 1992;43:833-42.
- 18. Santos M, Fonseca C, Godoy M. Eficácia e segurança do cateter "Pronto" para aspiração manual de trombo durante angioplastia primária no infarto agudo do miocárdio com elevação do segmento ST. Rev Bras Cardiol Invas. 2007;15: 141-4.
- Svilaas T, Vlaar P, Horst I, et al. Thrombus aspiration during primary percutaneous coronary intervention. N Engl J Med. 2008;358:557-67.