

## Revista Portuguesa de Cardiologia Portuguese Journal of Cardiology www.revportcardiol.org



### IMAGE IN CARDIOLOGY

# Giant left ventricular pseudoaneurysm: A silent catastrophe $^{st}$

# Pseudoaneurisma gigante do ventrículo esquerdo - catástrofe silenciosa

Nuno Antunes\*, Vasco Dias, Isabel Sá, Sofia Cabral, Pinheiro Vieira, Severo Torres

Serviço de Cardiologia, Centro Hospitalar do Porto, Porto, Portugal

Received 3 April 2012; accepted 3 May 2012 Available online 23 October 2012

Pseudoaneurysms are a serious complication of myocardial infarction but can be asymptomatic and only detected by chance in patients with previous subclinical events.

The images presented are of a 62-year-old man, a smoker, with no history of heart disease, admitted to our hospital for community-acquired pneumonia. The chest X-ray on admission showed cardiomegaly and the electrocardiogram showed Q waves in the inferior leads. Transthoracic echocardiography revealed mild left chamber dilatation and severe left ventricular systolic dysfunction, with an aneurysmal sac, 8 cm in diameter, involving the basal portion of the posterior, inferior and lateral walls and containing a thrombus (Figures 1 and 2). Since unequivocal differential diagnosis between aneurysm and pseudoaneurysm was not possible with this technique, magnetic resonance imaging was performed, which revealed an old extensive inferior infarction, extending to the adjacent portion of the right ventricle, with inferior myocardial wall rupture. A diagnosis was thus established of pseudoaneurysm in the inferior and posterior walls, containing an organized thrombus (Figures 3 and 4). Cardiac catheterization showed single-vessel disease with chronic occlusion of the mid segment of the right coronary artery. Surgical repair was proposed but the patient refused. He remained clinically stable in NYHA class II for 10 months after discharge, but was then lost to follow-up.

\* Please cite this article as: Antunes N, et al. Pseudoaneurisma gigante do ventrículo esquerdo- catástrofe silenciosa. Rev Port Cardiol. 2012. doi:10.1016/j.repc.2012.05.010.

\* Corresponding author.

*E-mail addresses*: nunopimentaantunes@yahoo.com, nunopimentaantunes@hotmail.com (N. Antunes).

This case illustrates the value of complementary imaging techniques for correct diagnosis of a complication of an extensive asymptomatic infarction.

#### Ethical disclosures

**Protection of human and animal subjects.** The authors declare that no experiments were performed on humans or animals for this investigation.

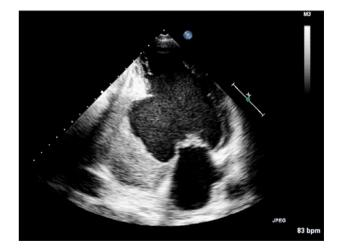

**Figure 1** Transthoracic echocardiogram in apical 2-chamber view, showing a large aneurysmal sac in the basal and mid segments of the inferior wall containing a thrombus. Myocardial rupture cannot be confirmed.

2174-2049/\$ - see front matter © 2012 Sociedade Portuguesa de Cardiologia. Published by Elsevier España, S.L. All rights reserved.

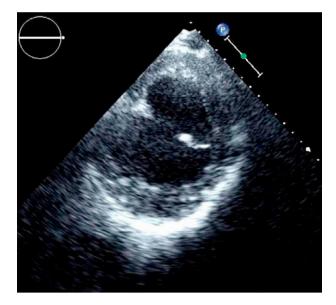

**Figure 2** Transthoracic echocardiogram, short-axis view of the left ventricle, showing a large aneurysmal sac in postero-inferior location.

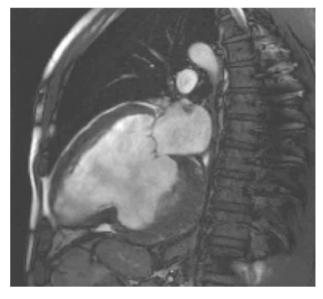

**Figure 3** Cardiac magnetic resonance, cine gradient echo image in 2-chamber view, showing a large aneurysmal sac in the basal and mid segments of the inferior wall. The mitral valve does not appear to be compromised.

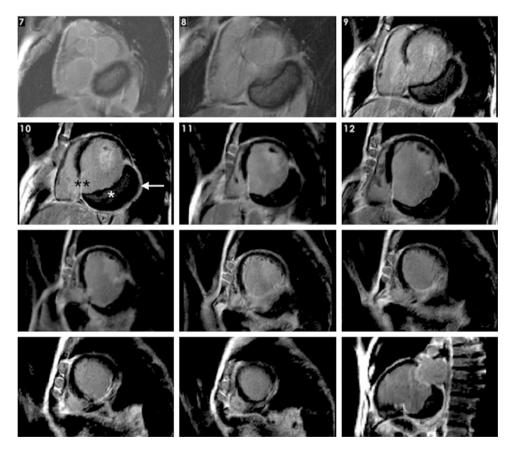

**Figure 4** Delayed enhancement cardiac magnetic resonance images, in short-axis view from the base to the apex and 2-chamber view (right bottom corner), showing transmural infarction of the inferior basal and mid segments. The basal inferior segment of the left ventricular wall consists of a giant thrombus (\*), infarcted myocardium (\*\*) and pericardium (arrow), confirming a pseudoaneurysm.

**Confidentiality of data.** The authors declare that they have followed the protocols of their work center on the publication of patient data and that all the patients included in the study have received sufficient information and have given their informed consent in writing to participate in the study. **Right to privacy and informed consent.** The authors declare that no patient data appears in this article.

### **Conflicts of interest**

The authors have no conflicts of interest to declare.