





IMAGE IN CARDIOLOGY

## 

## Sequências short-long-short como indutores de taquicardia ventricular

Bruno Cordeiro Piçarra<sup>a,\*</sup>, Mário Oliveira<sup>b</sup>, Duarte Cacela<sup>b</sup>, Luísa Branco<sup>b</sup>, Pedro silva Cunha<sup>b</sup>, Manuel Nogueira da Silva<sup>b</sup>, Rui Cruz Ferreira<sup>b</sup>

<sup>a</sup> Serviço de Cardiologia, Hospital do Espírito Santo, Évora, Portugal <sup>b</sup> Serviço de Cardiologia, Hospital de Santa Marta, Lisboa, Portugal

Received 14 April 2011; accepted 22 August 2011 Available online 16 December 2011

Premature ventricular or R-on-T extrasystoles are associated with spontaneous ventricular tachycardia (VT). However, the mechanisms that trigger VT are not fully understood.

We present images of a rhythm strip with DII-like morphology from a 58-year-old man with a history of hypertension, type 2 diabetes, dyslipidemia and a biological aortic valve prosthesis implanted in 2005. He was routinely medicated with warfarin, ramipril, carvedilol (6.25 mg bid), spironolactone (50 mg/d) and metformin.

Due to recent onset of atrial flutter with 2:1 atrioventricular conduction, he underwent elective electrical cardioversion with biphasic synchronized shock, and was started on amiodarone. Around 24h after cardioversion he suffered syncope accompanied by profuse sweating and an ambulance was called.

Before arrival at the hospital calcium gluconate and insulin had been administered. The ECG on arrival revealed

\* Corresponding author.

periods of nonsustained VT triggered by a short-long-short sequence and he was admitted to the cardiac care unit. No further short-long-short sequences were recorded during hospital stay (Figure 1).

During hospitalization, M-mode, two-dimensional and Doppler echocardiography showed left ventricular dilatation (end-diastolic volume: 63 mm; end-systolic volume: 54 mm), with mild concentric wall hypertrophy (ventricular septum: 13 mm; posterior wall: 13 mm) and severe global systolic dysfunction (ejection fraction: 30%); impaired right ventricular systolic function; biological aortic valve prosthesis functioning normally; and moderate tricuspid regurgitation, with estimated pulmonary artery systolic pressure of 66 mmHg.

Holter ECG monitoring revealed sinus rhythm and left bundle branch block, with maximum heart rate (HR) of 83 bpm, mean 64 bpm and minimum 38 bpm, 86 RR pauses of >2.0 s, 4231 polymorphic ventricular extrasystoles, 4167 isolated ventricular extrasystoles (3941 of them in bigeminy), 23 pairs and 5 salvoes, the most rapid of four complexes with HR of 154 bpm.

In view of his bradyarrhythmia and severe global systolic dysfunction, the patient was subsequently implanted with a cardiac resynchronizer and defibrillator.

<sup>\*</sup> Please cite this article as: Cordeiro Piçarra, B, et al. Sequências *short-long-short* como indutores de taquicardia ventricular. doi 10.1016/j.repc.2011.10.006.

E-mail address: bcpicarra@hotmail.com (B. Cordeiro Piçarra).

<sup>2174-2049/\$ -</sup> see front matter © 2011 Sociedade Portuguesa de Cardiologia. Published by Elsevier España, S.L. All rights reserved.

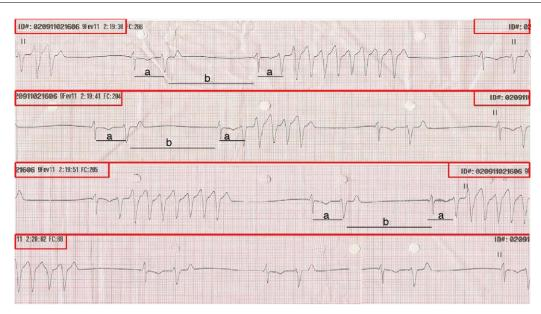

**Figure 1** Rhythm strip with DII-like morphology, of about 30 s, showing a ''short (a)-long (b)-short (a)'' sequence as the factor triggering unsustained VT. The red rectangles indicate that the lower strip is the continuation of the upper strip. (For interpretation of the reference to color in this figure legend, the reader is referred to the web version of the article.)

The authors illustrate the case of a patient with selflimited VT, the triggering mechanism being short-long-short cycles of ventricular ectopic beats.

## **Conflicts of interest**

The authors have no conflicts of interest to declare.