

Revista Portuguesa de **Cardiologia**Portuguese Journal of Cardiology



www.revportcardiol.org

IMAGE IN CARDIOLOGY

Rare forms of pediatric congenital right ventricular fistulae



Fístulas congénitas pediátricas raras do ventrículo direito

Natália Noronha*, Pedro Pires Epifânio, Paula Martins, António Pires, António Marinho, Eduardo Castela

Serviço de Cardiologia Pediátrica, Hospital Pediátrico de Coimbra, Centro Hospitalar e Universitário de Coimbra, Coimbra, Portugal

Received 6 January 2017; accepted 31 January 2017 Available online 21 April 2018

Abnormal vascular connections to the right ventricle (RV) are rare congenital malformations. The majority of cases are diagnosed incidentally, and most patients are asymptomatic. The authors present three cases of right ventricular fistulae of non-coronary origin.

Case 1

A 2-year-old asymptomatic boy with a heart murmur underwent an echocardiogram which showed turbulent flow in the subaortic region. He was catheterized and the aortic angiogram revealed a hemodynamically insignificant fistulous tract between the right sinus of Valsalva and the RV (Figure 1).

Case 2

A 3-year-old asymptomatic boy was referred due to a murmur suggestive of a ventricular septal defect. In the echocardiogram, a turbulent flow was evident in the proxi-

Figure 1 Aortography showing a fistula between the right sinus of Valsalva and the right ventricle.

mal ascending aorta, as well as in the right ventricular wall. In order to clarify the morphology of this apparent fistulous tract, he underwent a cardiac computerized tomography scan, which confirmed the presence of a fistula between the ascending aorta and the RV (Figure 2).

E-mail address: natalianoronhaf@gmail.com (N. Noronha).

^{*} Corresponding author.

454 N. Noronha et al.

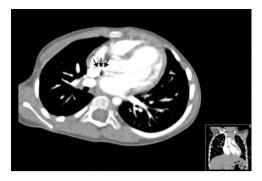

Figure 2 Cardiac computerized tomography scan showing a fistula between the ascending aorta and the right ventricle.

Case 3

A 19-day-old baby boy was admitted to a Pediatric Intensive Care Unit following cardiorespiratory arrest of unknown cause. Cardiac catheterization to rule out anomalous coronary artery anatomy was performed and the right ventricular angiogram revealed a fistulous tract between the RV and the pulmonary artery (Figure 3).

Conclusions

The majority of congenital fistulae to the RV originate in the coronary artery bed. Other sites of origin, such as those demonstrated in these cases, are exceedingly rare. To the

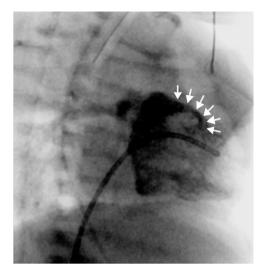

Figure 3 Ventriculography showing a fistula between the RV and the main pulmonary artery.

best of our knowledge, few have been reported during infancy. As these fistulae were found accidentally, we opted for a conservative approach.

Conflicts of interest

The authors have no conflicts of interest to declare.