

IMAGE IN CARDIOLOGY

A divided ventricle: A rare case of hypertrophic cardiomyopathy with 'burned out' apex

Revista Portuguesa de

Cardiologia

Portuguese Journal of **Cardiology** www.revportcardiol.org

Ventrículo dividido - um caso raro de cardiomiopatia hipertrófica

Marina Fernandes^{a,*}, Vítor Hugo Pereira^a, Olga Azevedo^a, Mário Lourenço^a, Inocência Machado^a, Nuno Bettencourt^b, António Lourenço^a

^a Serviço de Cardiologia, Centro Hospitalar do Alto Ave, Guimarães, Portugal ^b Hospital de Alfena, Alfena, Portugal

Received 2 September 2014; accepted 15 November 2014 Available online 3 April 2015

Case report

A 61-year-old patient underwent transthoracic echocardiography which showed left ventricular (LV) hypertrophy and a structure with similar density to the myocardium, located at the level of the LV mid segments (Figure 1A and B, red arrows), dividing the ventricle into two parts and communicating via a small flow (Figure 1C, orange arrow). The basal half of the LV was hypertrophied and trabeculated and presented preserved myocardial contraction, while the apical half was aneurysmatic. A thrombus was detected on follow-up echocardiography (Figure 1D).

* Corresponding author. *E-mail address*: a35904@hotmail.com (M. Fernandes).

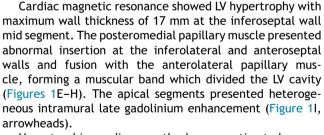

Hypertrophic cardiomyopathy has an estimated prevalence of 1 in 500 individuals. However, the presence of a ventricular aneurysm is quite rare, described in only 2% of these patients, and carries a poor prognosis. Overt heart failure, embolic events and ventricular dysrhythmia are possible complications that often cause morbidity and mortality.

This clinical case stands out from previous cases described in the literature, because the apical aneurysm

http://dx.doi.org/10.1016/j.repc.2014.11.013

0870-2551/© 2014 Sociedade Portuguesa de Cardiologia. Published by Elsevier España, S.L.U. All rights reserved.





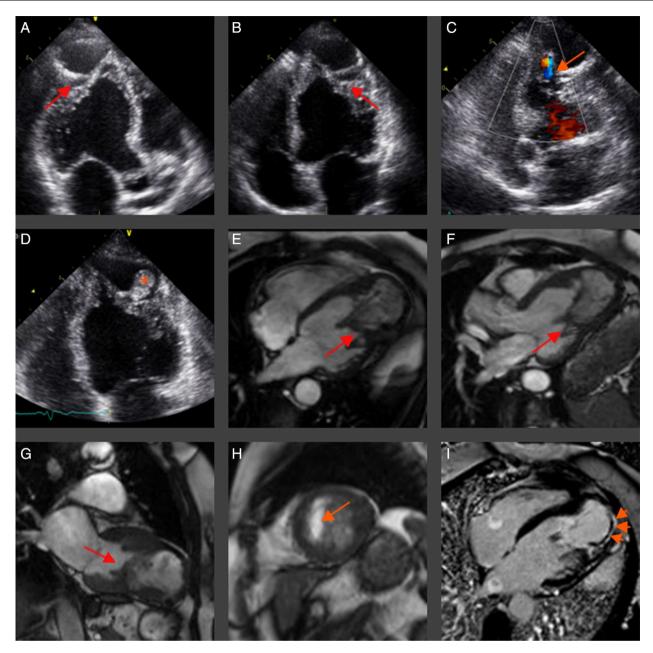

Figure 1 Echocardiographic and cardiac magnetic resonance images of a case of hypertrophic cardiomyopathy with 'burned out' apex complicated by an apical thrombus.

is very large and the displacement of papillary muscles is very pronounced, giving the appearance of separating the ventricle into two chambers.

Ethical disclosures

Protection of human and animal subjects. The authors declare that no experiments were performed on humans or animals for this study.

Confidentiality of data. The authors declare that no patient data appear in this article.

Right to privacy and informed consent. The authors declare that no patient data appear in this article.

Conflicts of interest

The authors have no conflicts of interest to declare.