

Revista Portuguesa de Cardiologia Portuguese Journal of Cardiology www.revportcardiol.org



IMAGE IN CARDIOLOGY

Acute aortic dissection complicated by aorto-right ventricular fistula



Disseção aguda da aorta complicada por fístula aorta-ventrículo direita

Paulo Fonseca*, Adelaide Dias, Nuno Bettencourt, Nuno Ferreira, Conceição Fonseca, Vasco Gama

Serviço de Cardiologia, Centro Hospitalar de Vila Nova de Gaia/Espinho, Vila Nova de Gaia, Portugal

Received 2 June 2014; accepted 31 July 2014 Available online 14 November 2014

A 68-year-old man with a history of systemic hypertension and chronic renal failure was admitted to our emergency department with chest pain and dyspnea. He had undergone tube graft replacement of the ascending aorta due to an acute type A aortic dissection 10 years previously. On admission he was hypertensive and tachycardic with a continuous murmur at the left upper sternal border. The electrocardiogram revealed nonspecific repolarization abnormalities and the transthoracic echocardiogram showed a severely dilated aortic root with an intimal flap and continuous turbulent flow from the aortic root toward the right ventricle (Figures 1 and 2). There was moderate aortic regurgitation caused by poor leaflet coaptation. The right chambers were slightly dilated and both ventricles had normal systolic function. Chest computed tomography confirmed aortic root dissection with a fistula between the aortic false lumen and right ventricle (Figures 3 and 4). The coronary arteries were not involved. The patient was rejected for surgery due to very high surgical risk and died a few days later after sudden hypotension.

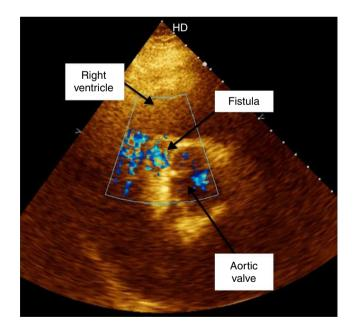

Figure 1 Transthoracic echocardiography, parasternal shortaxis view with color Doppler, demonstrating an aortic intimal flap and turbulent flow from the aortic root toward the right ventricle.

http://dx.doi.org/10.1016/j.repc.2014.07.005

0870-2551/© 2014 Sociedade Portuguesa de Cardiologia. Published by Elsevier España, S.L.U. All rights reserved.

Corresponding author.
E-mail address: paulobarbosafonseca@hotmail.com
(P. Fonseca).

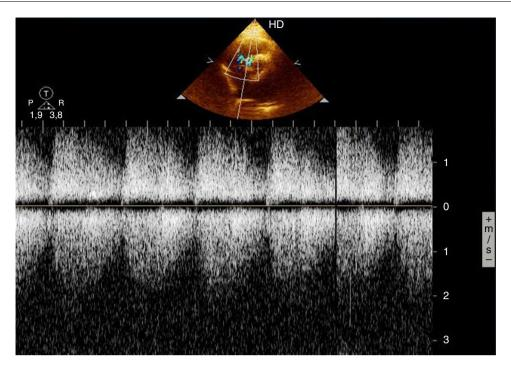

Figure 2 Continuous Doppler echocardiography showing continuous flow between the aortic root and right ventricle.

Aorto-right ventricular fistula is a very rare complication of aortic dissection. A significant proportion of patients with aortic dissection complicated by a fistula to the cardiac chambers have a history of prior cardiac surgery, predominantly aortic valve surgery. Postoperative pericardial adhesions may prevent free aortic rupture into the pericardial space, increasing the predisposition to penetrate into a neighboring cardiac chamber.

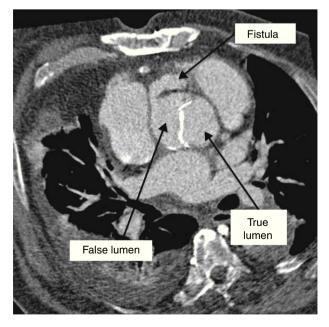

Figure 3 Computed tomography angiography demonstrating aortic root dissection and a fistula arising from the false lumen.

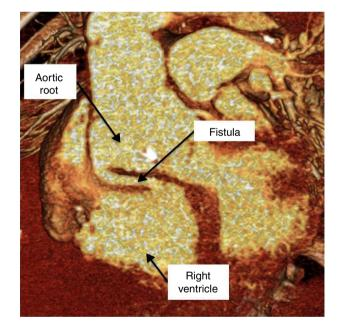

Figure 4 Three-dimensional computed tomography angiography showing a fistula between the aortic root and right ventricle.

Ethical disclosures

Protection of human and animal subjects. The authors declare that no experiments were performed on humans or animals for this study.

Confidentiality of data. The authors declare that they have followed the protocols of their work center on the publication of patient data.

Right to privacy and informed consent. The authors have obtained the written informed consent of the patients or subjects mentioned in the article. The corresponding author is in possession of this document.

Conflicts of interest

The authors have no conflicts of interest to declare.